

TAVI - Complication

Dr.med Thomas Schmitz
Contilia Herz- & Gefäßzentrum
Elisabeth Krankenhaus Essen

CASE 1



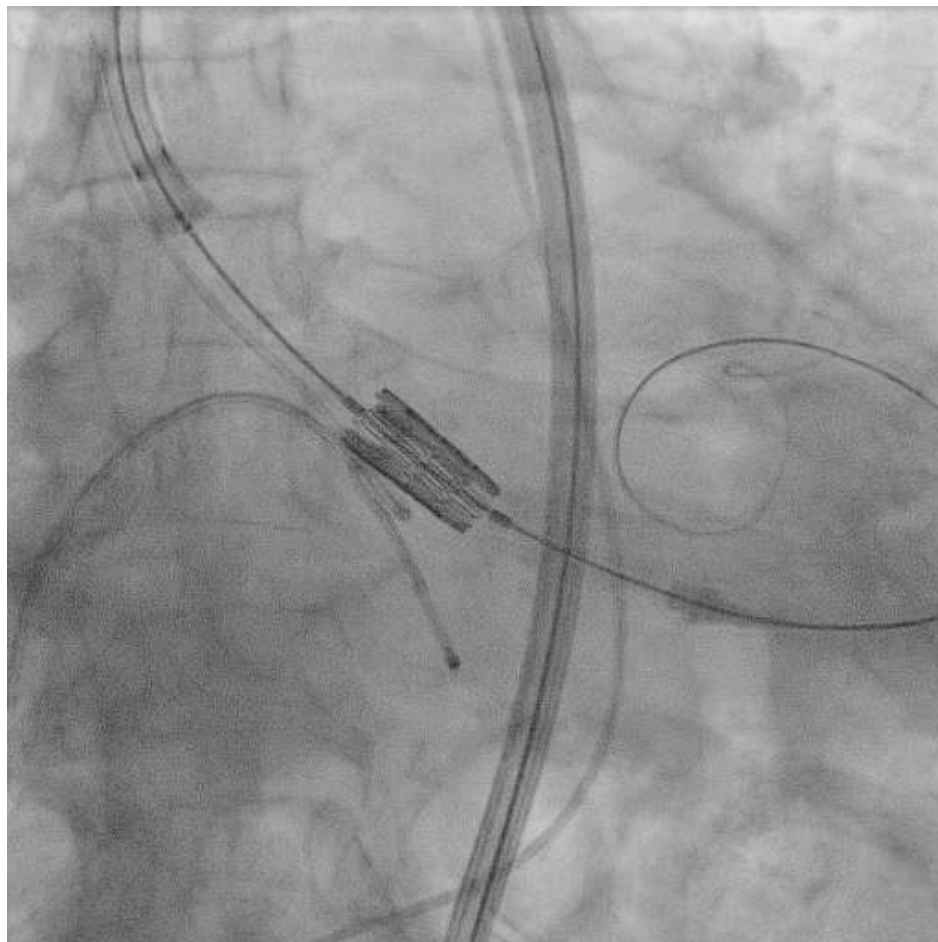

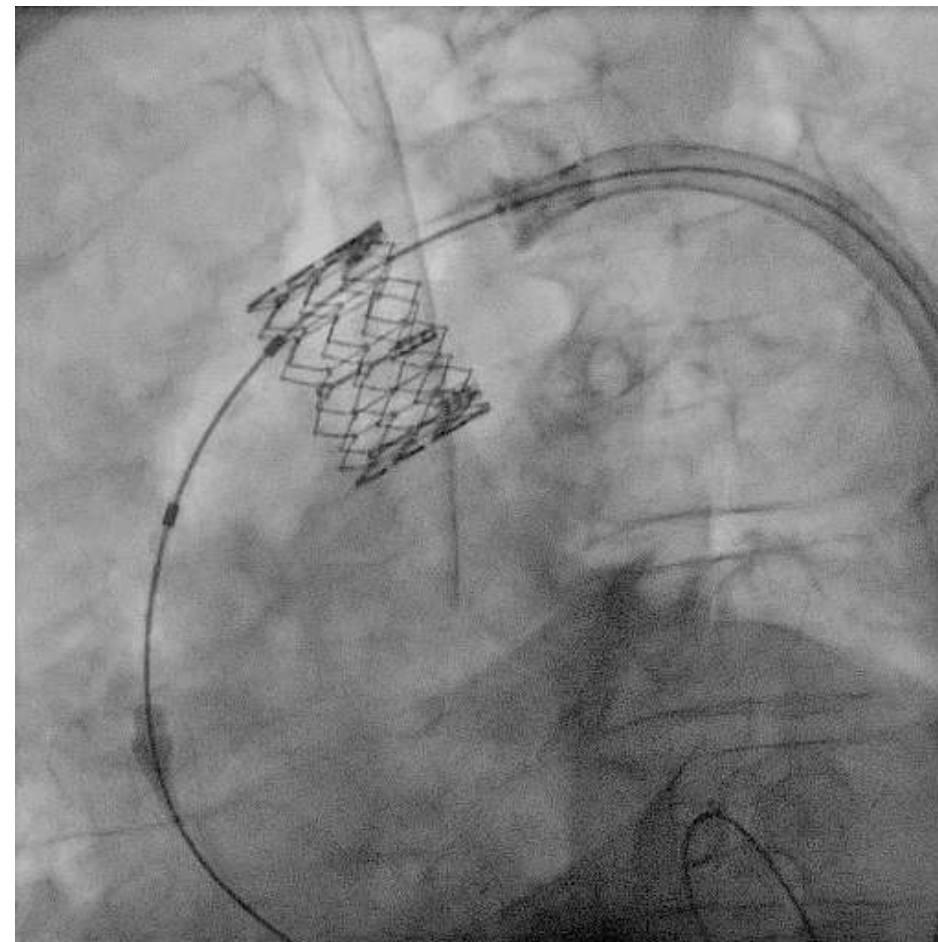

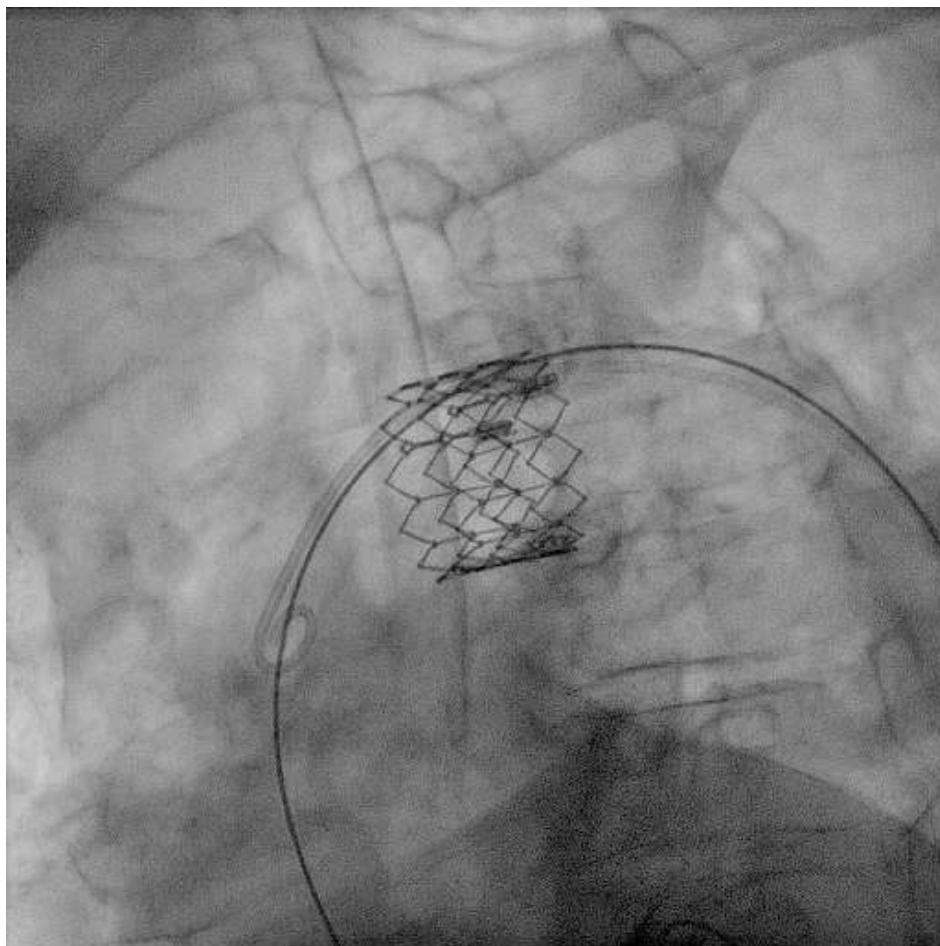

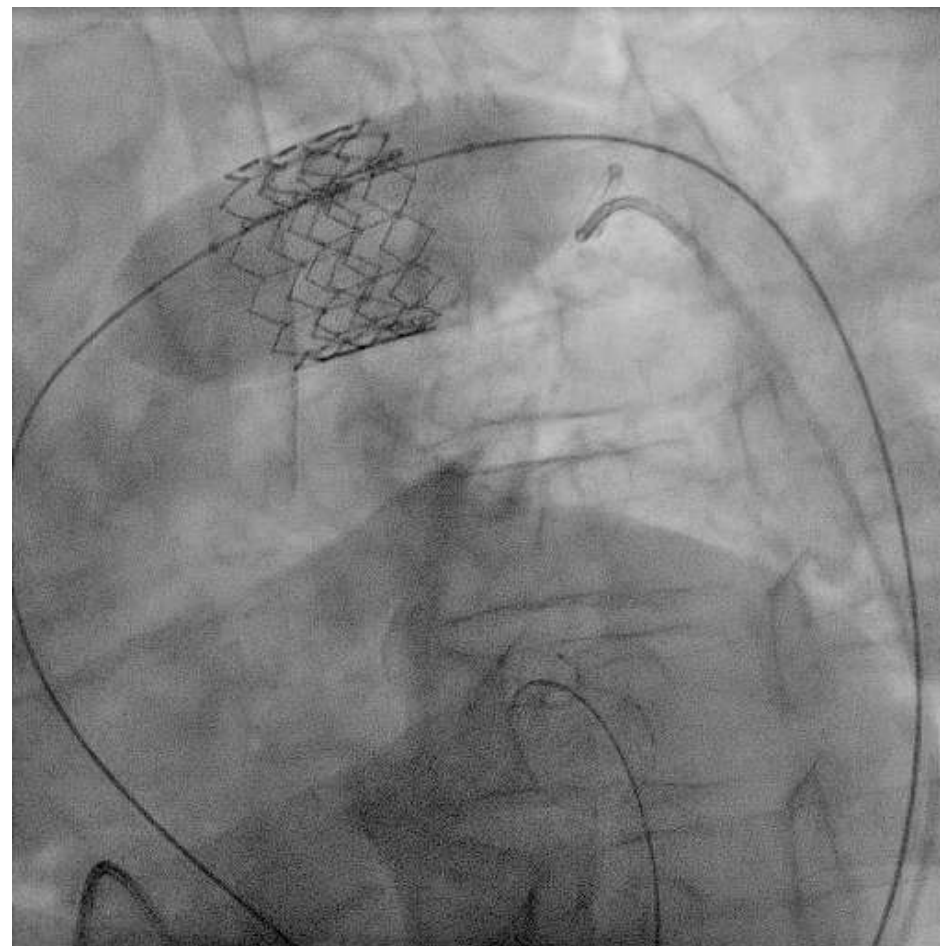

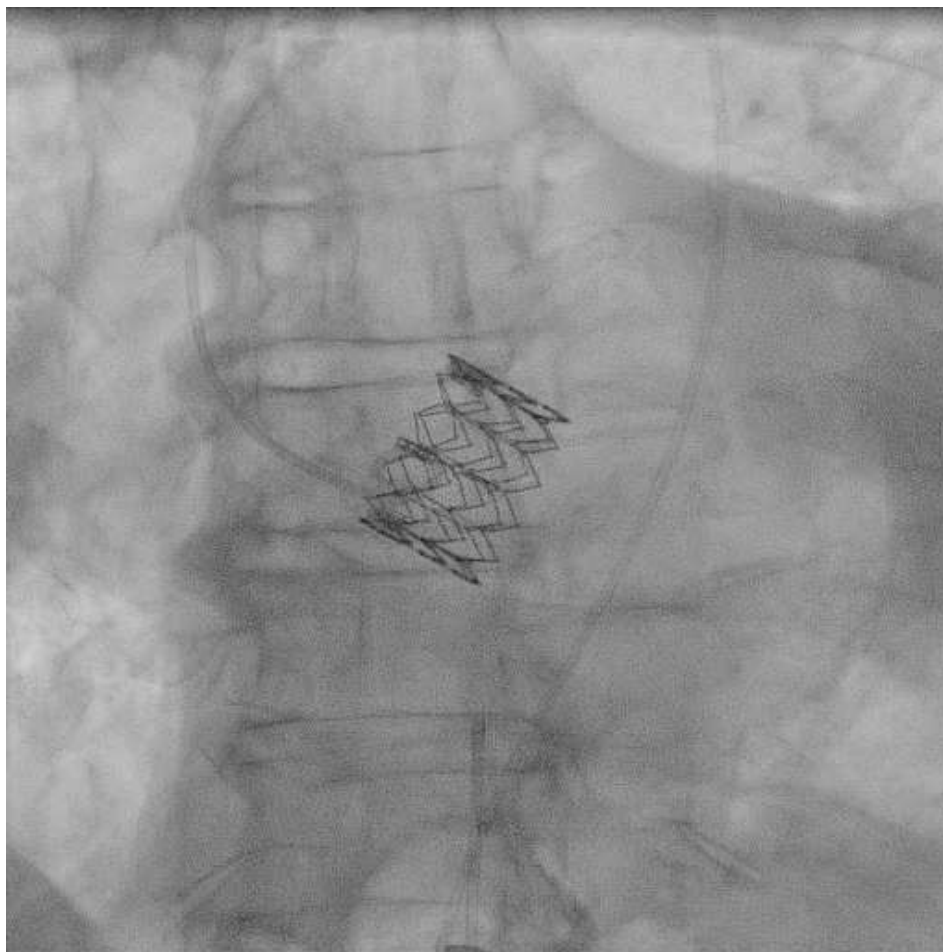

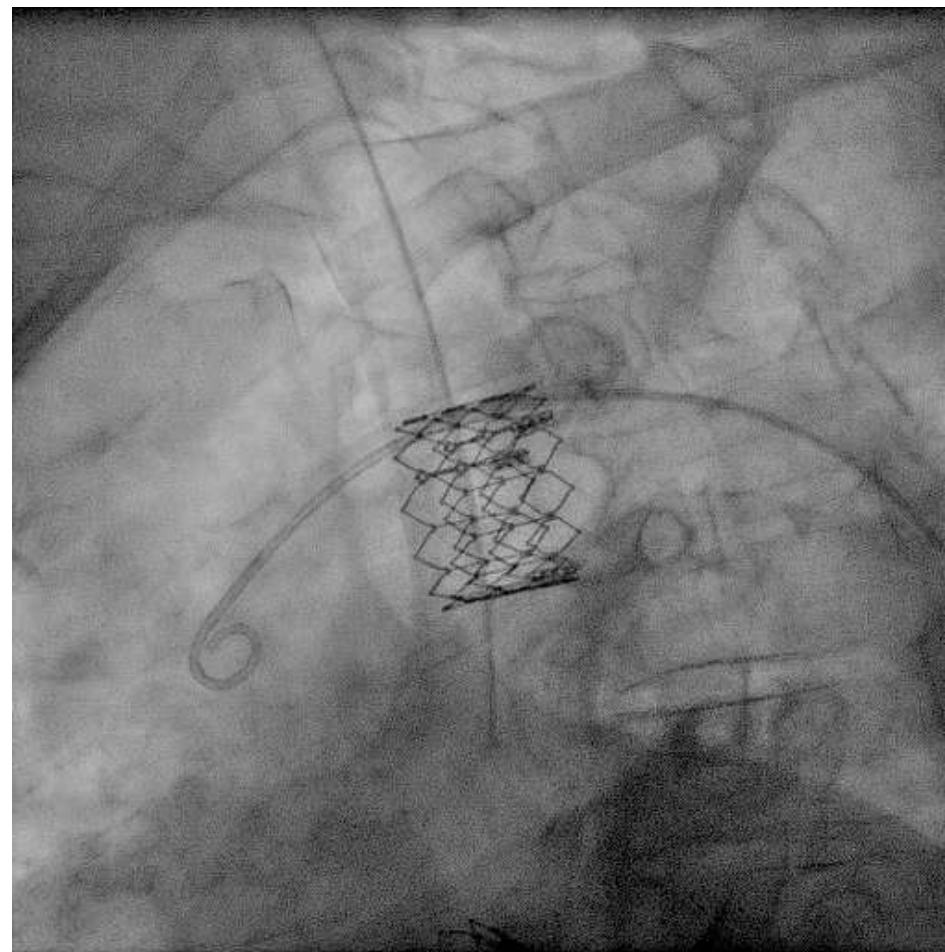

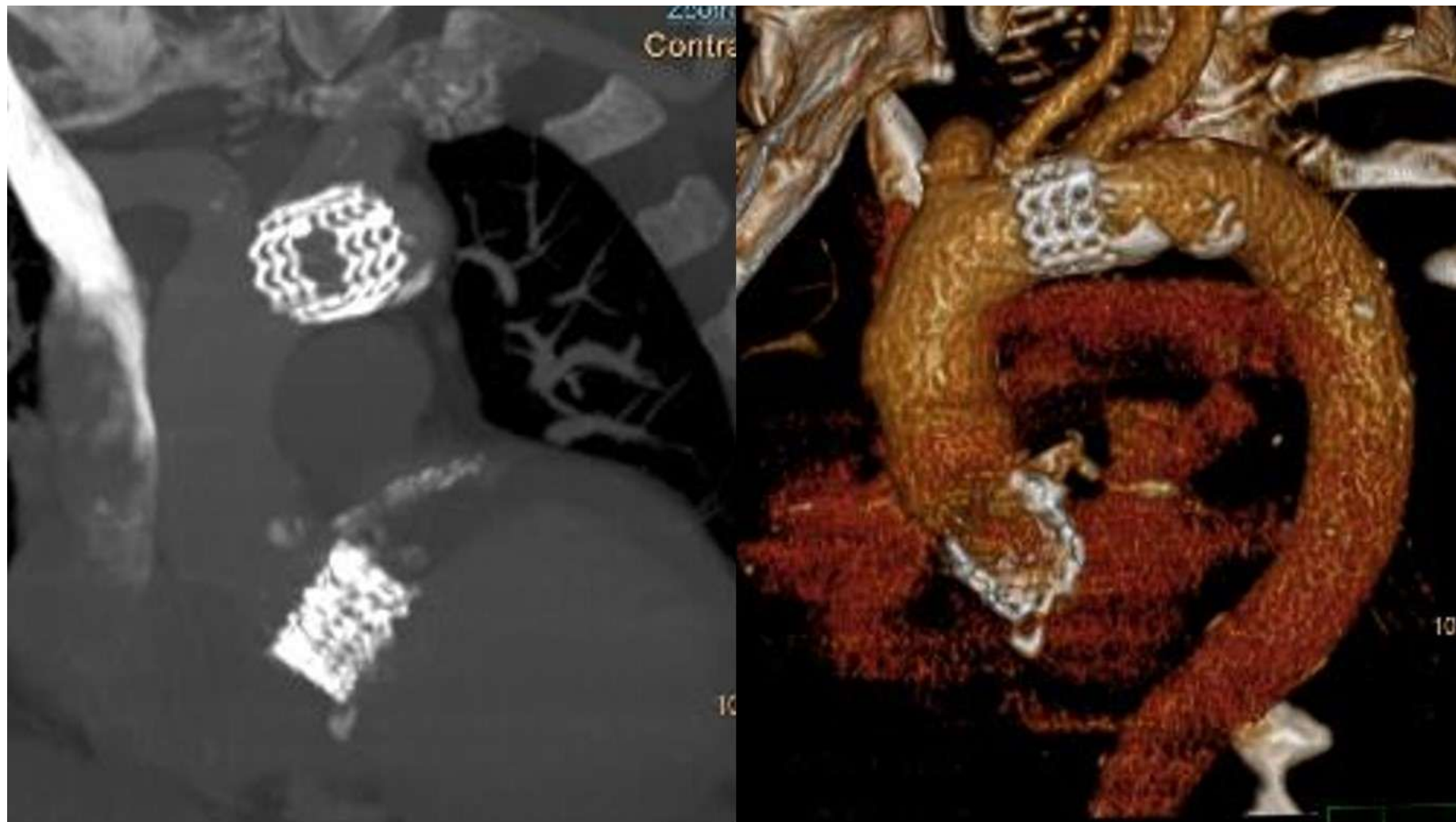

CASE 2

Dimmed background

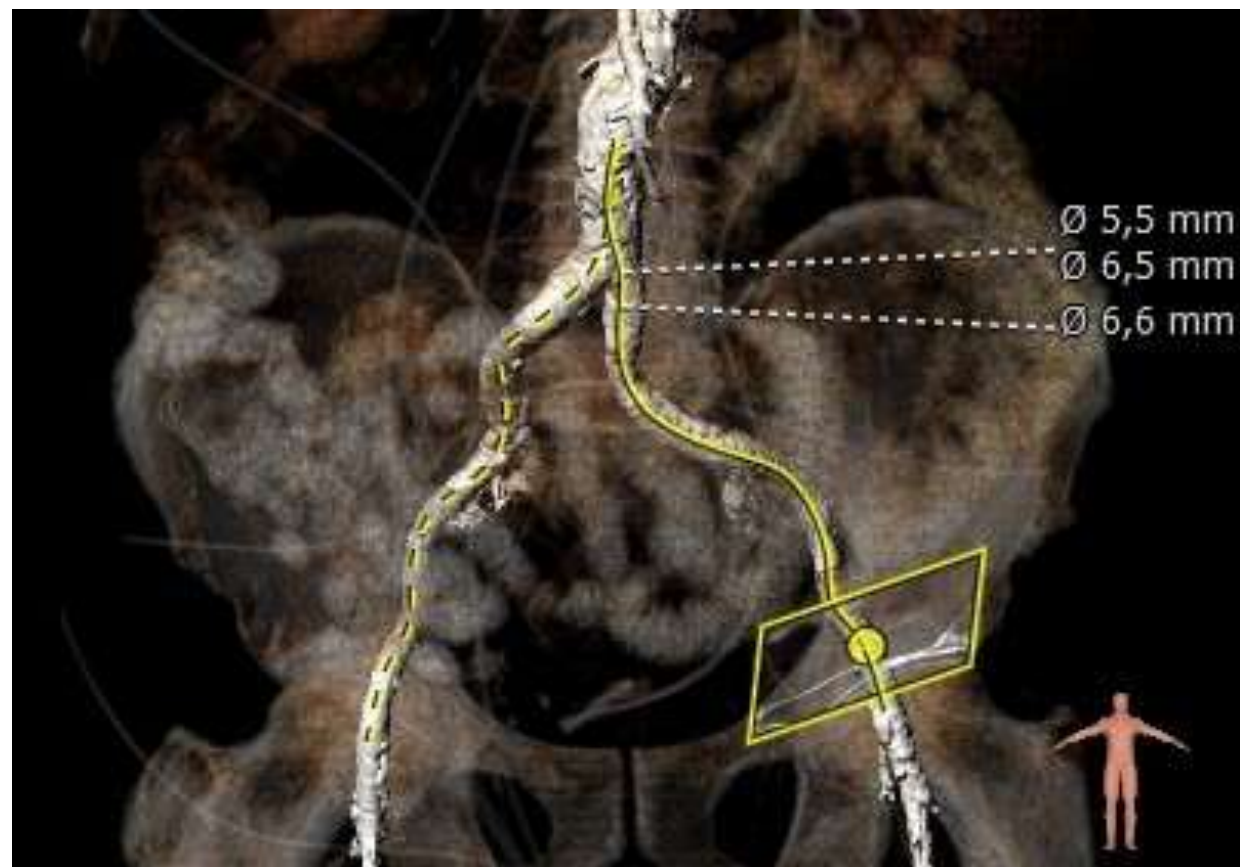

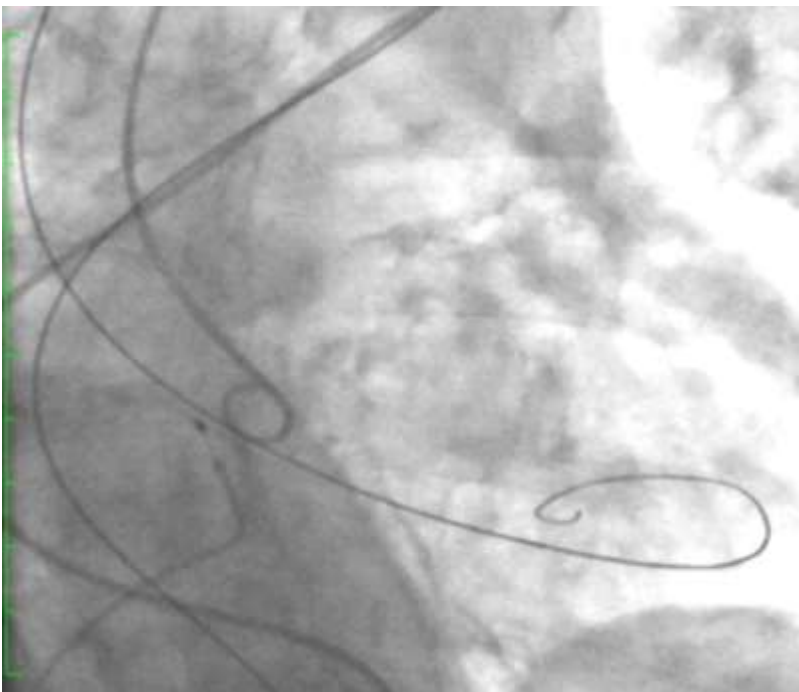

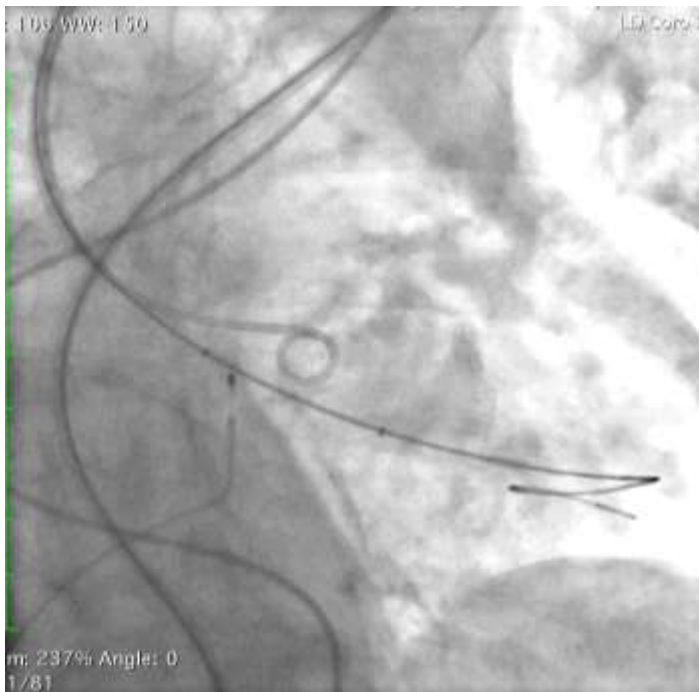

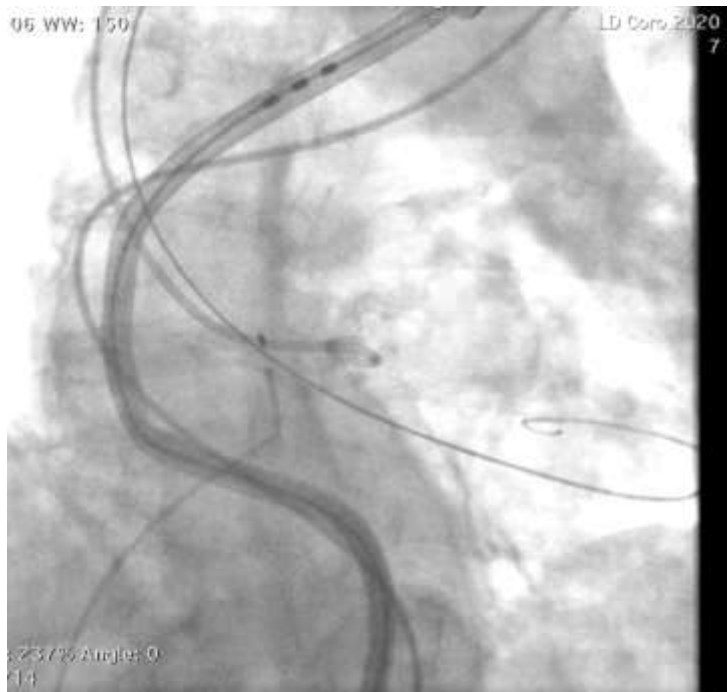

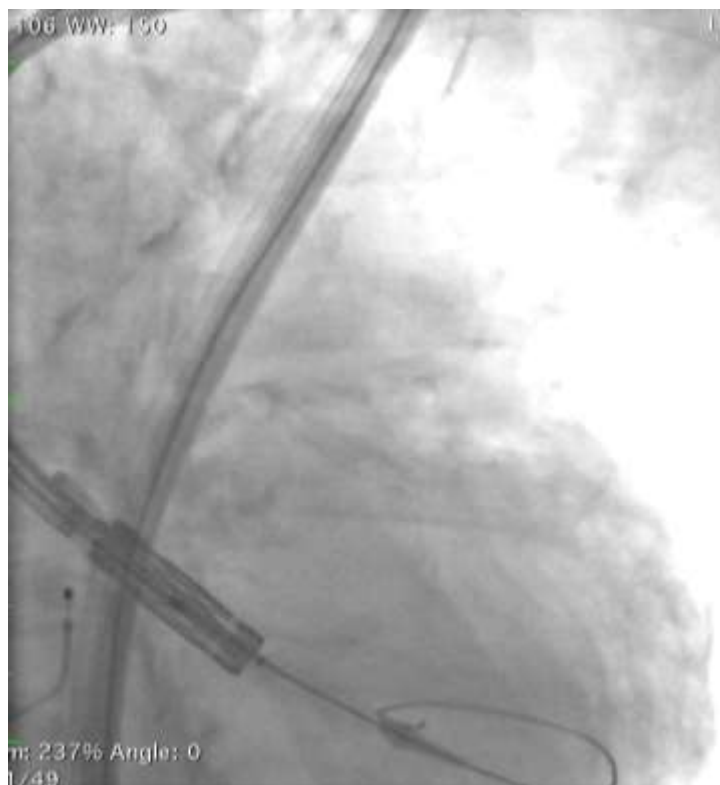

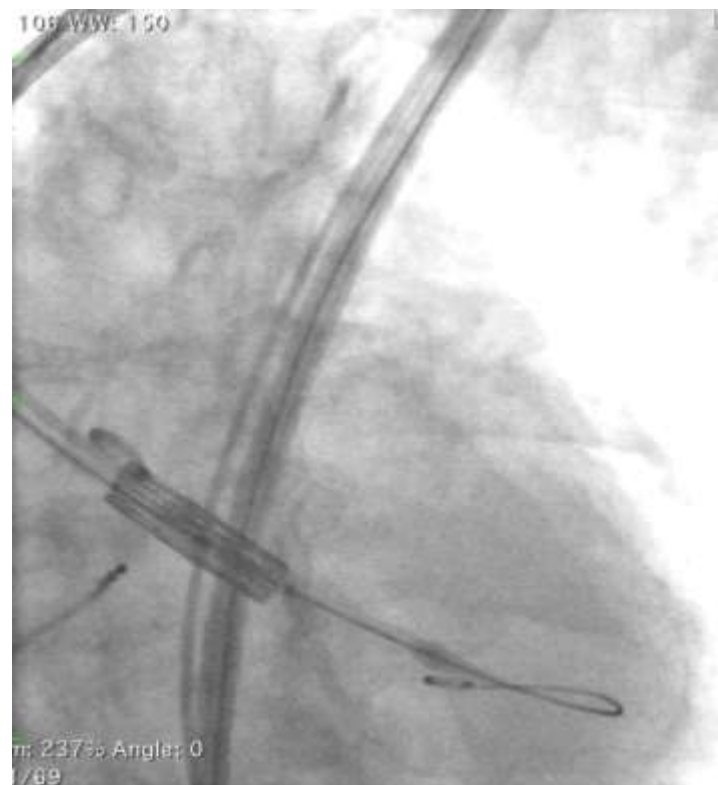

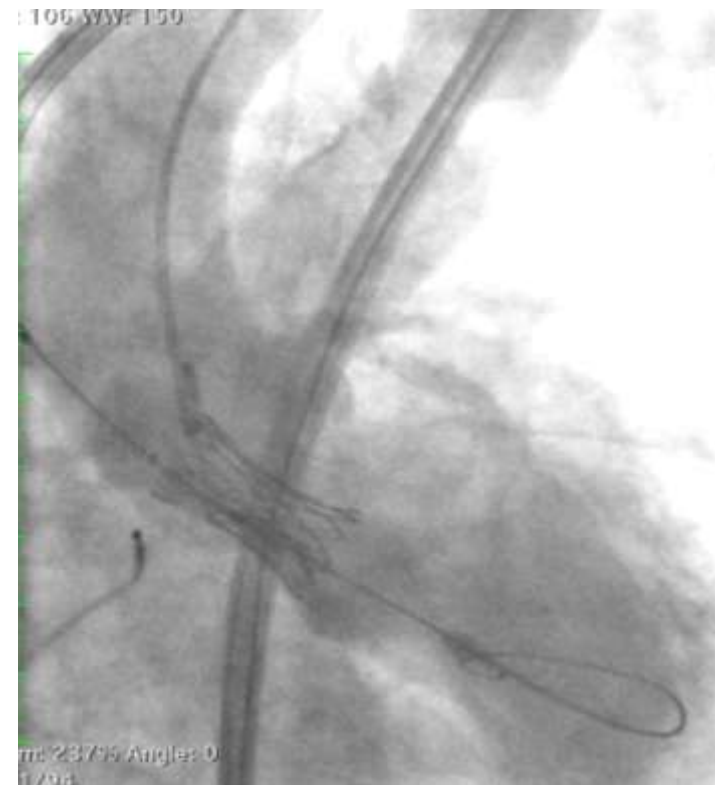

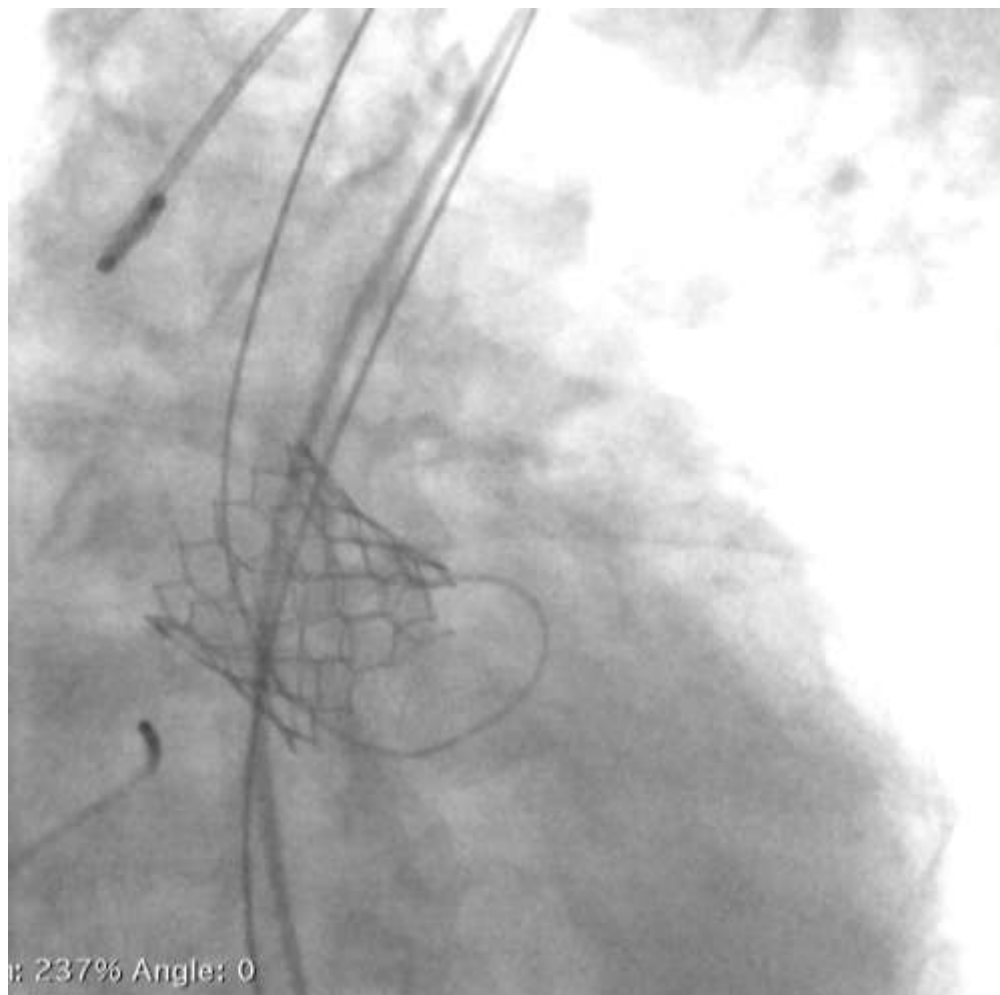

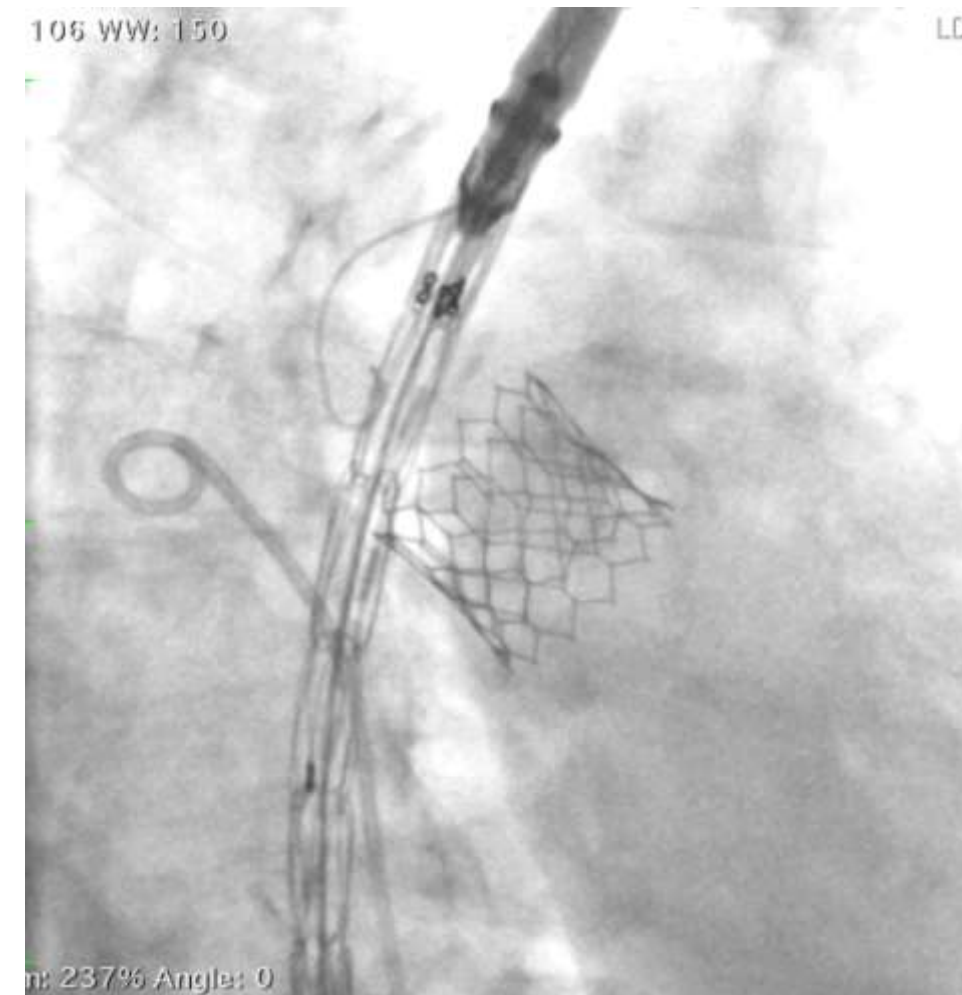

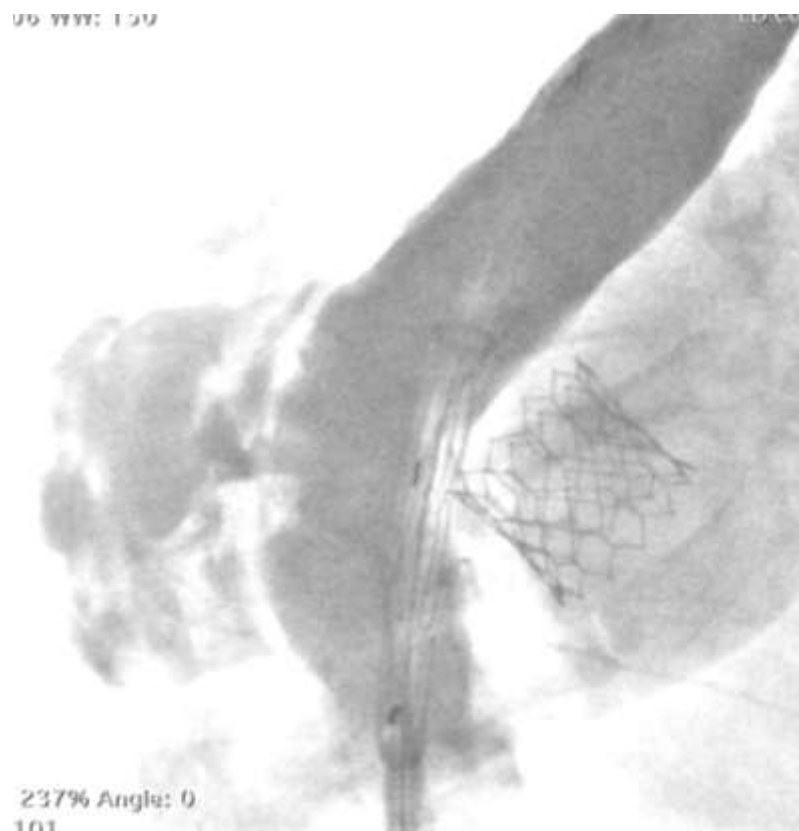

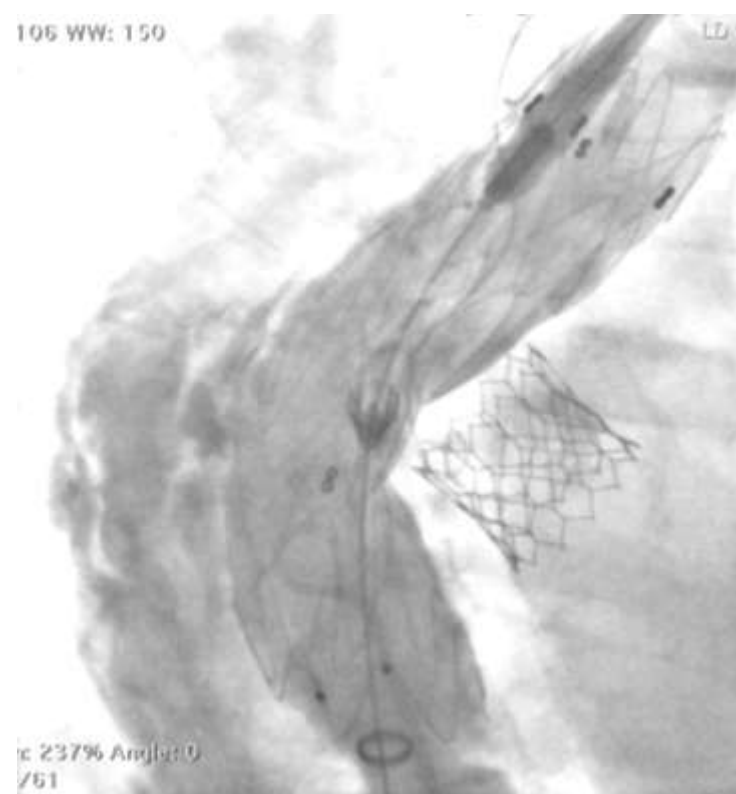

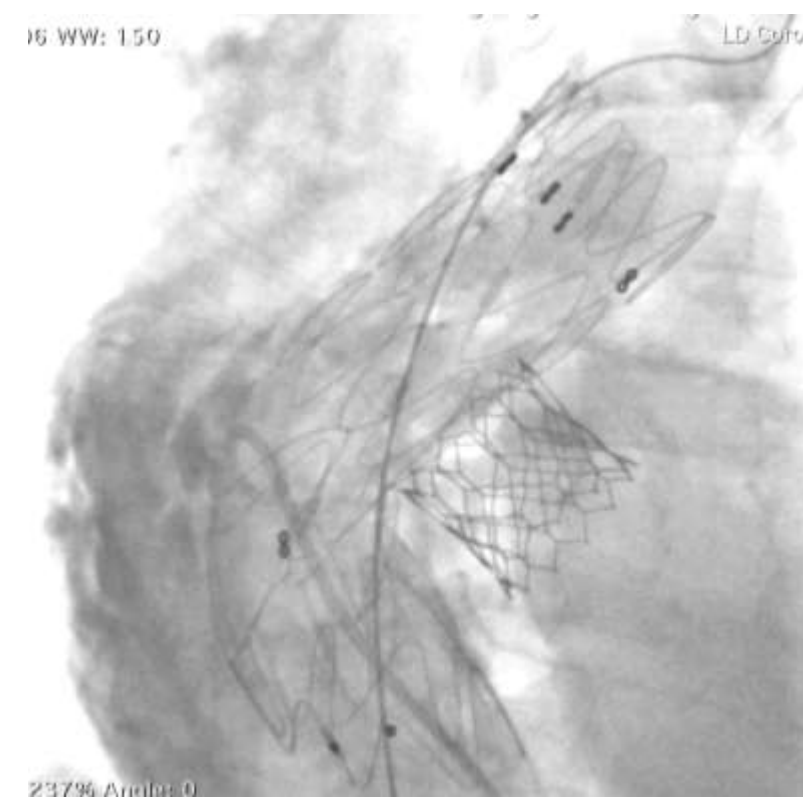

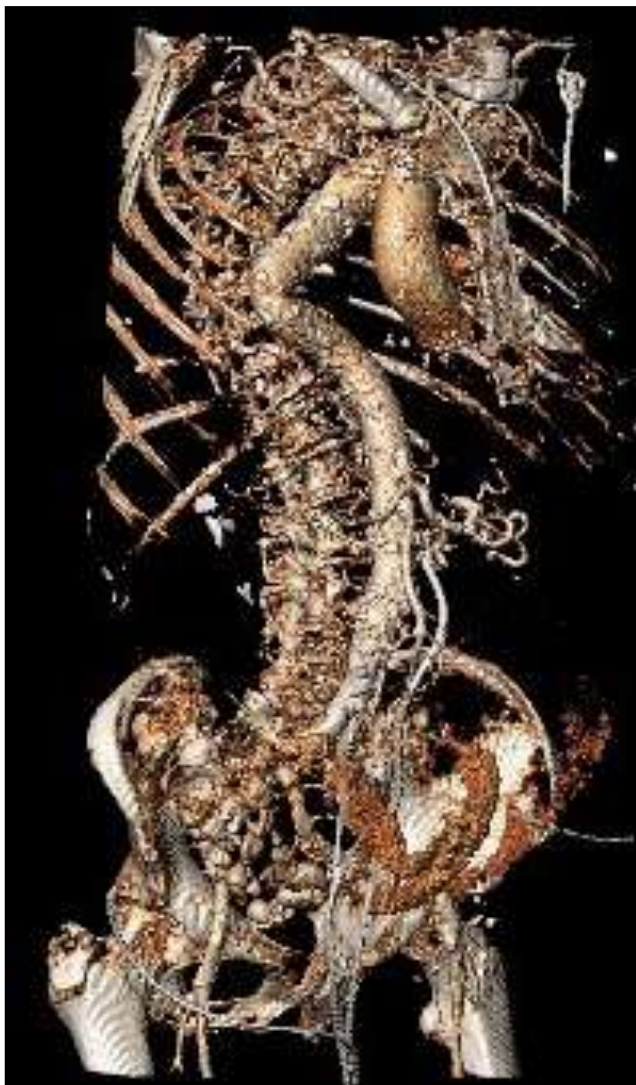

CASE 3



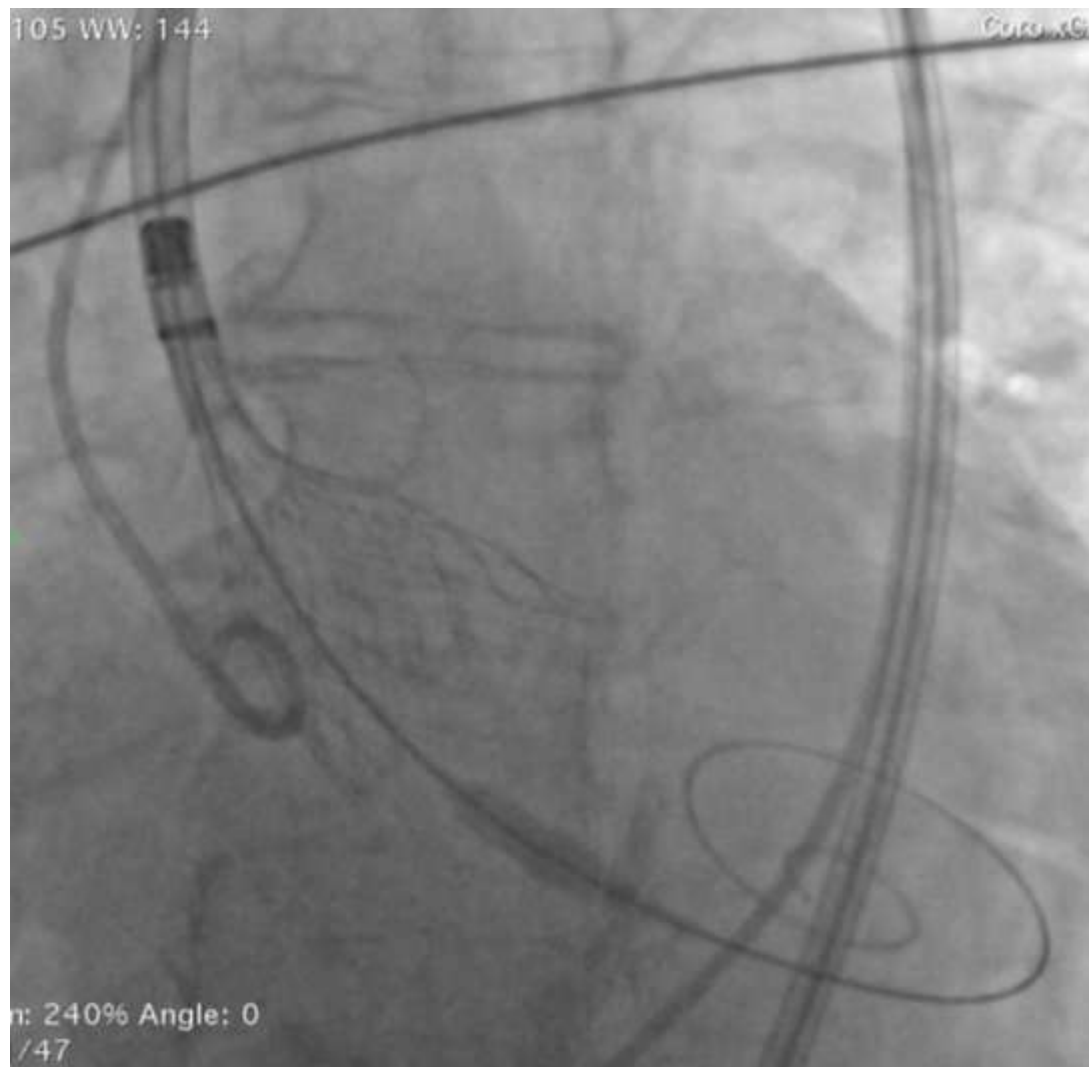

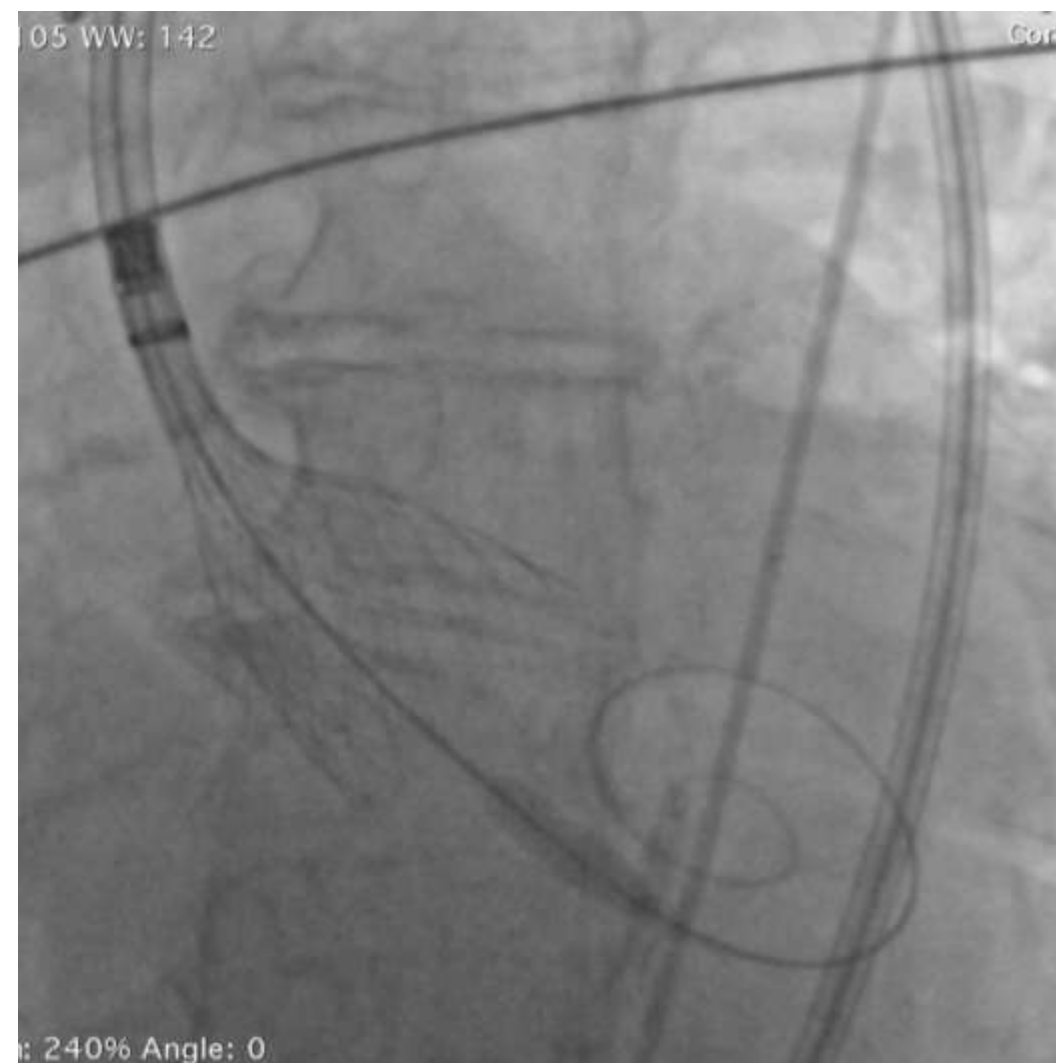

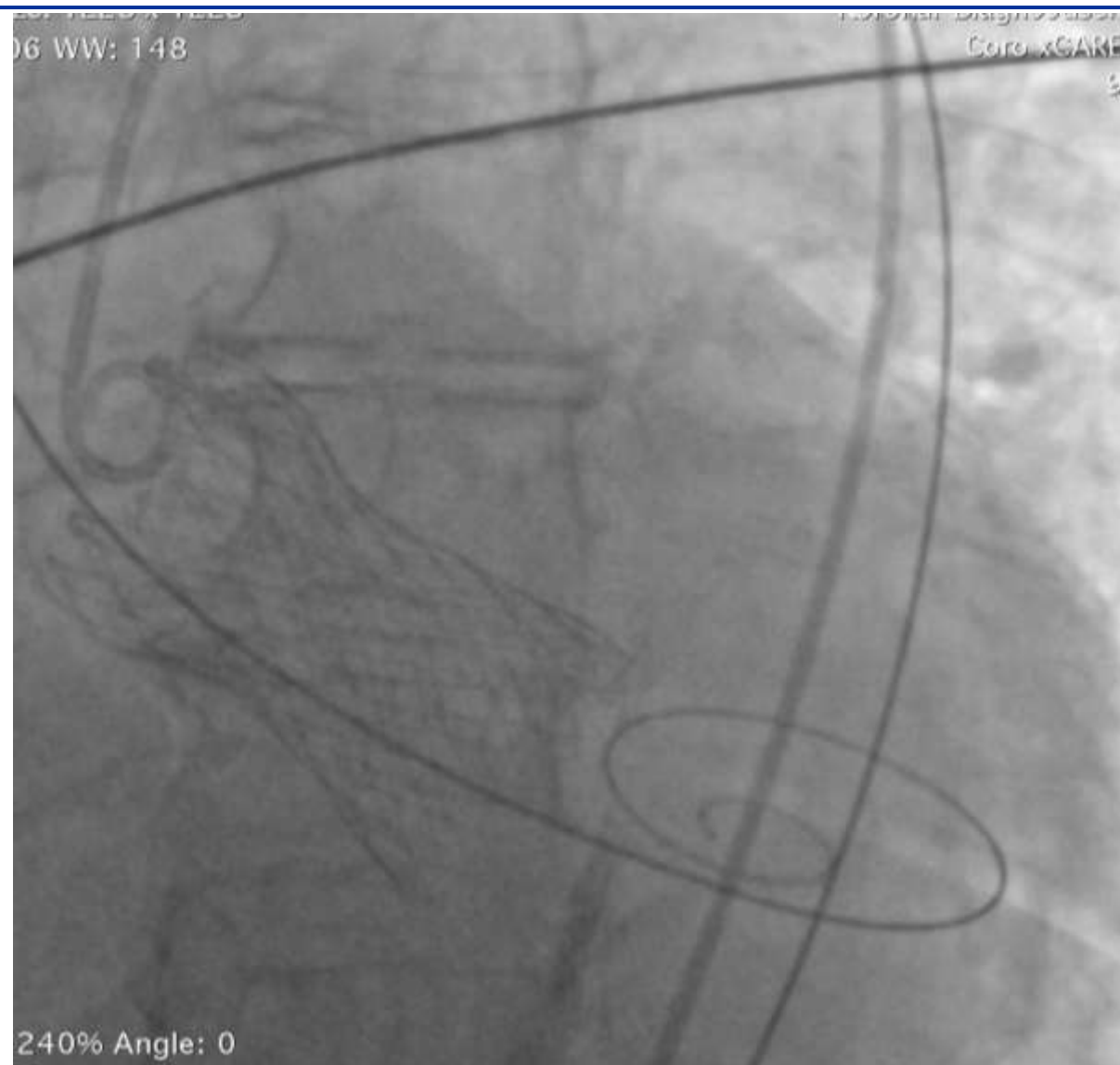

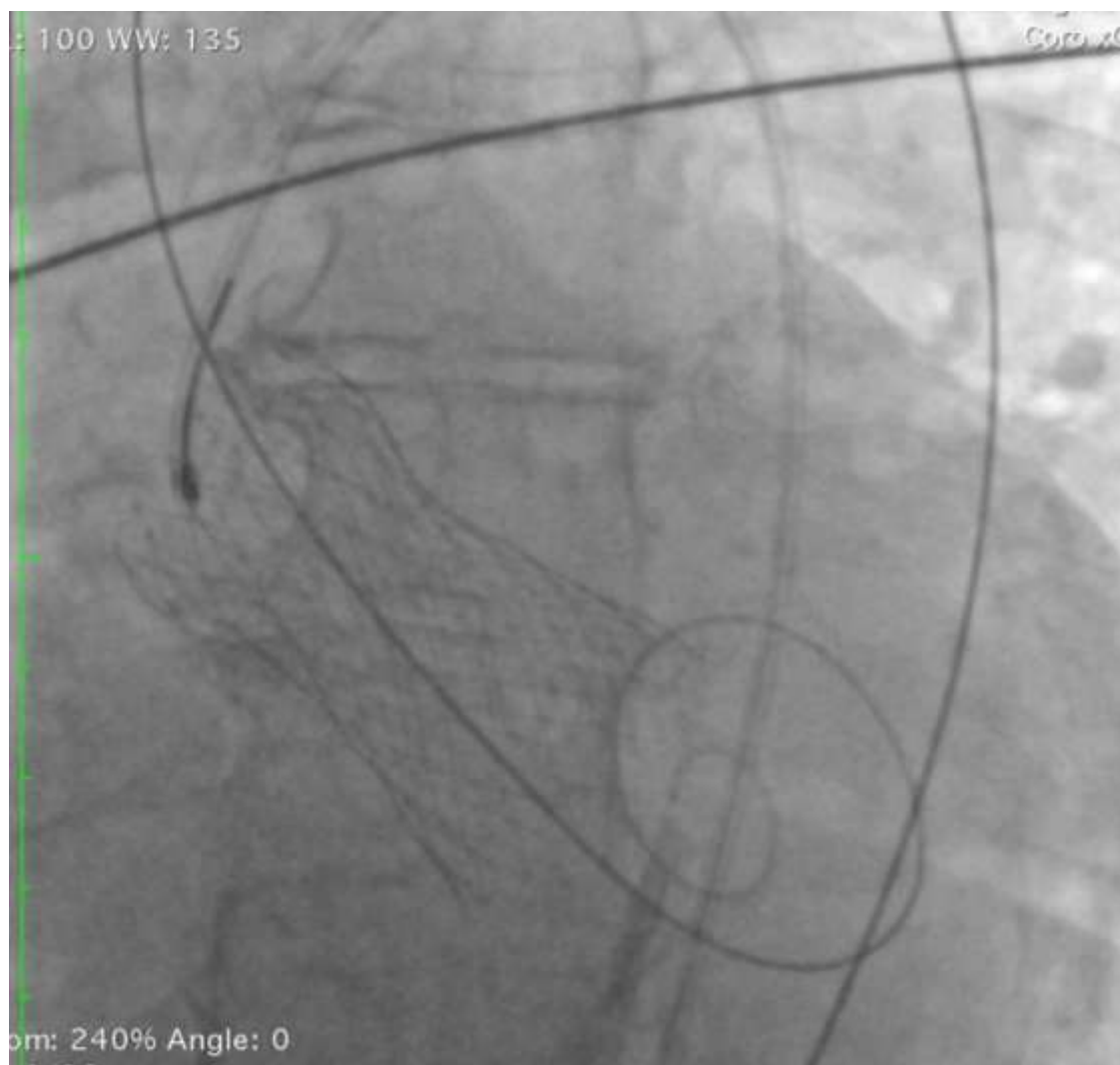

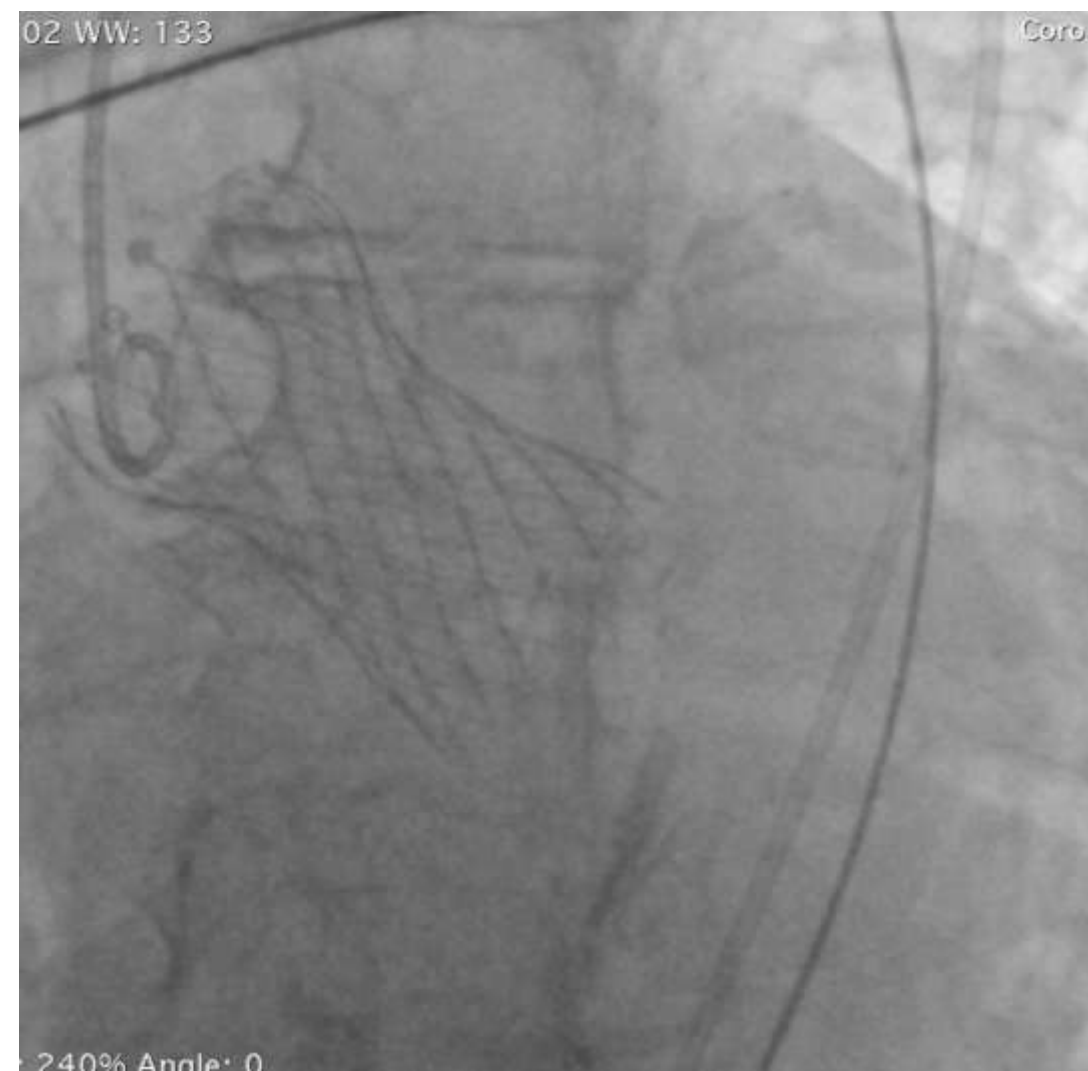

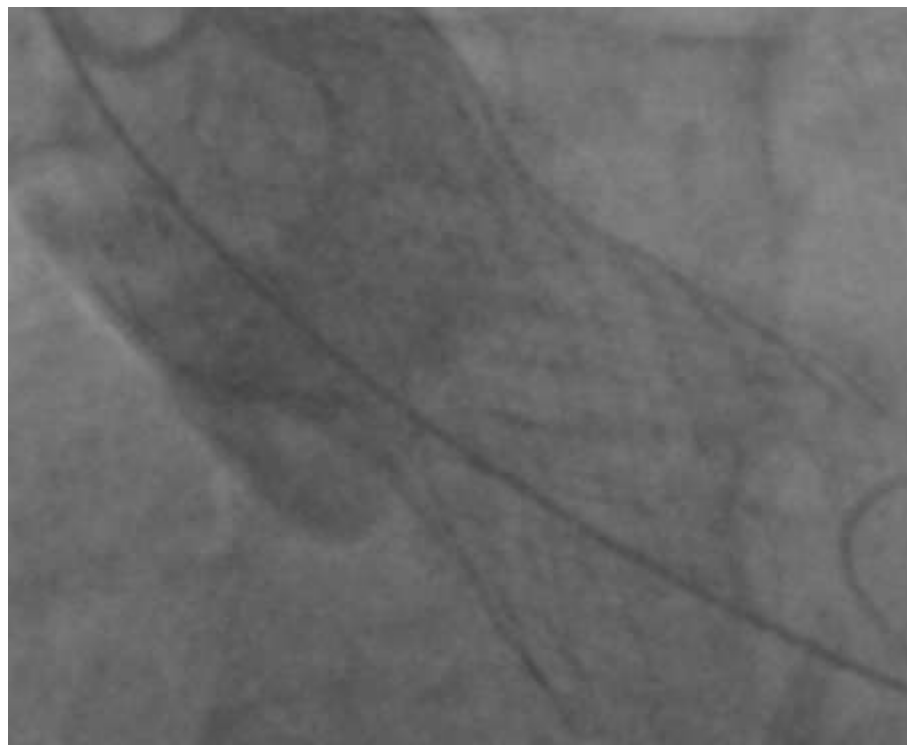

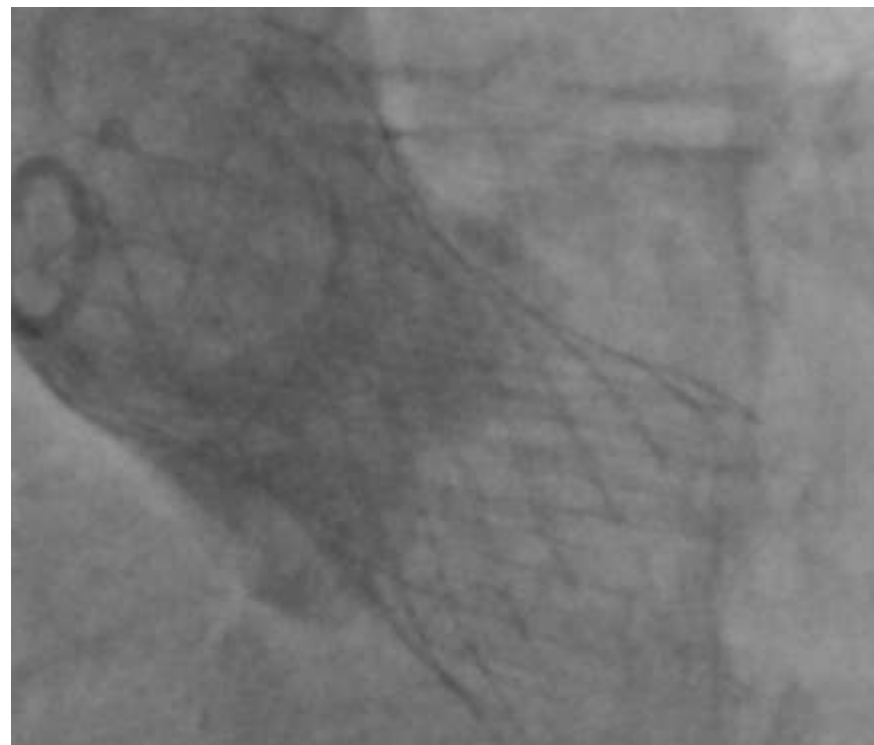

CASE 4



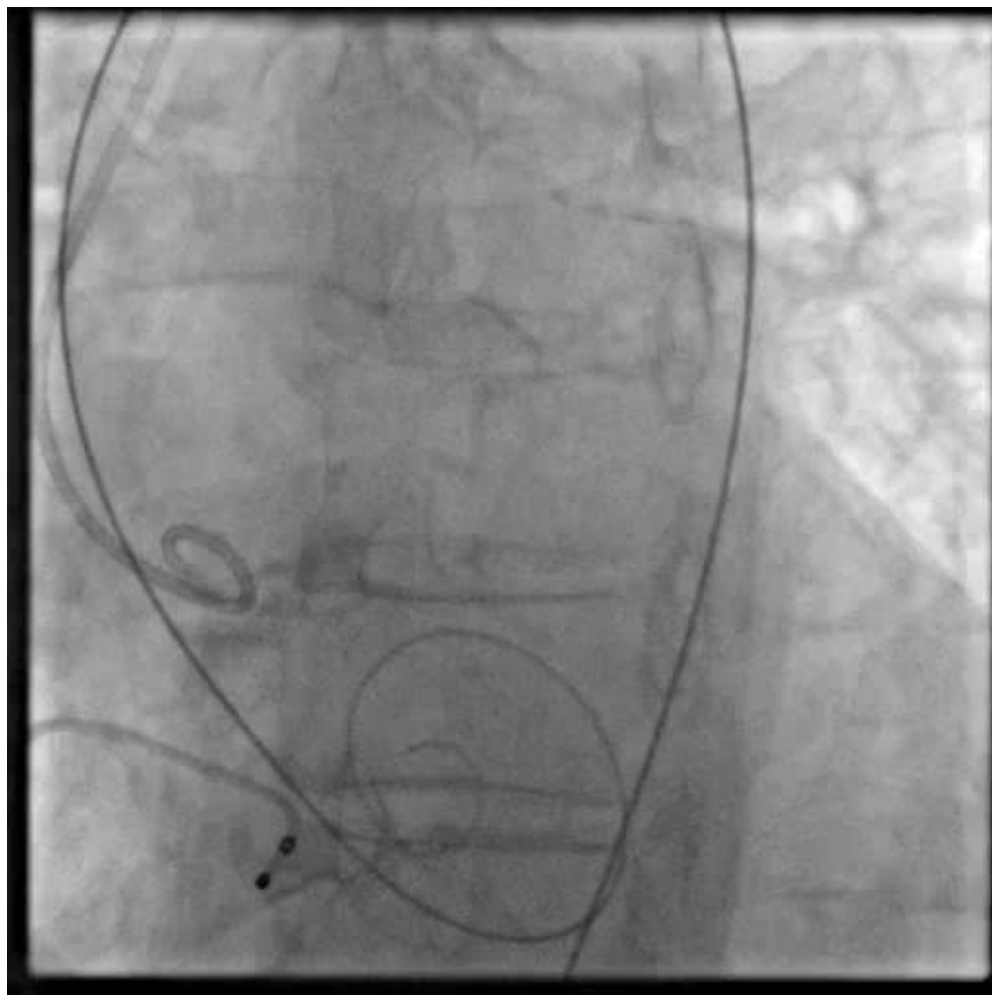

Gradient 148mmHg



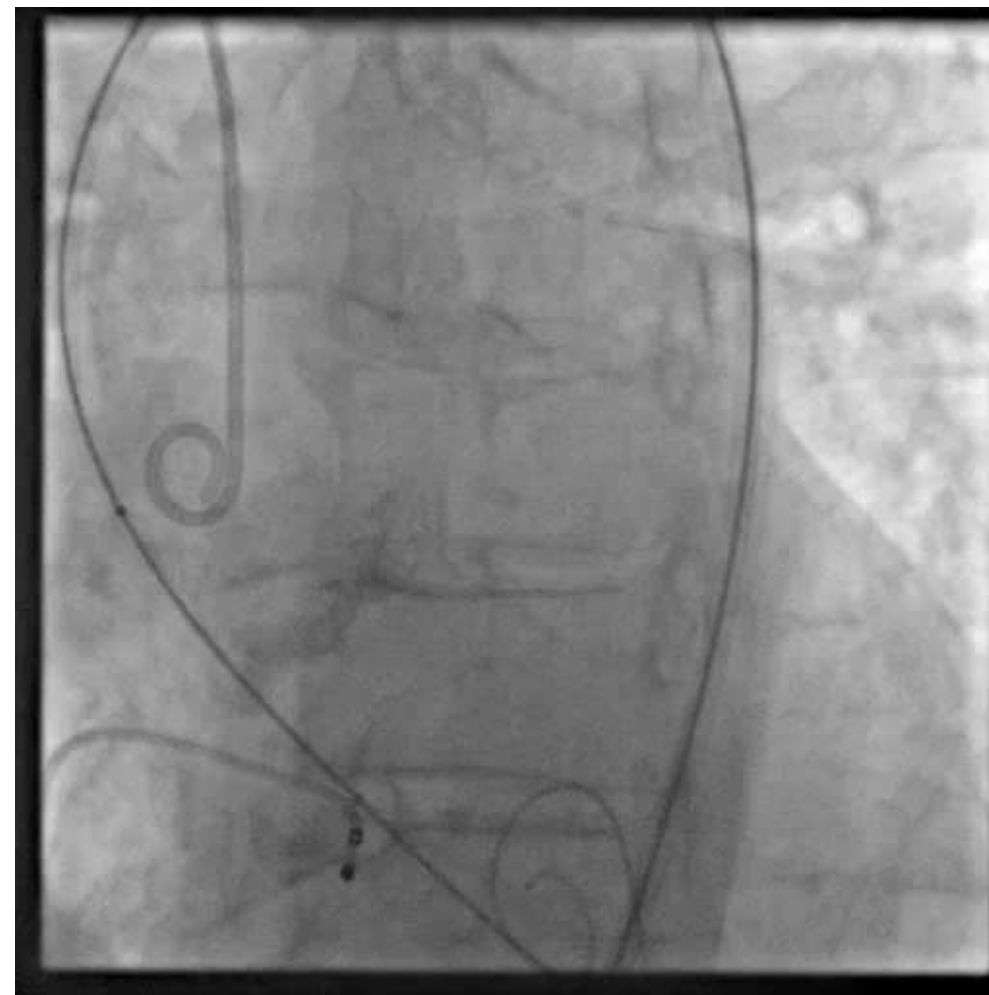

True, 23 mm



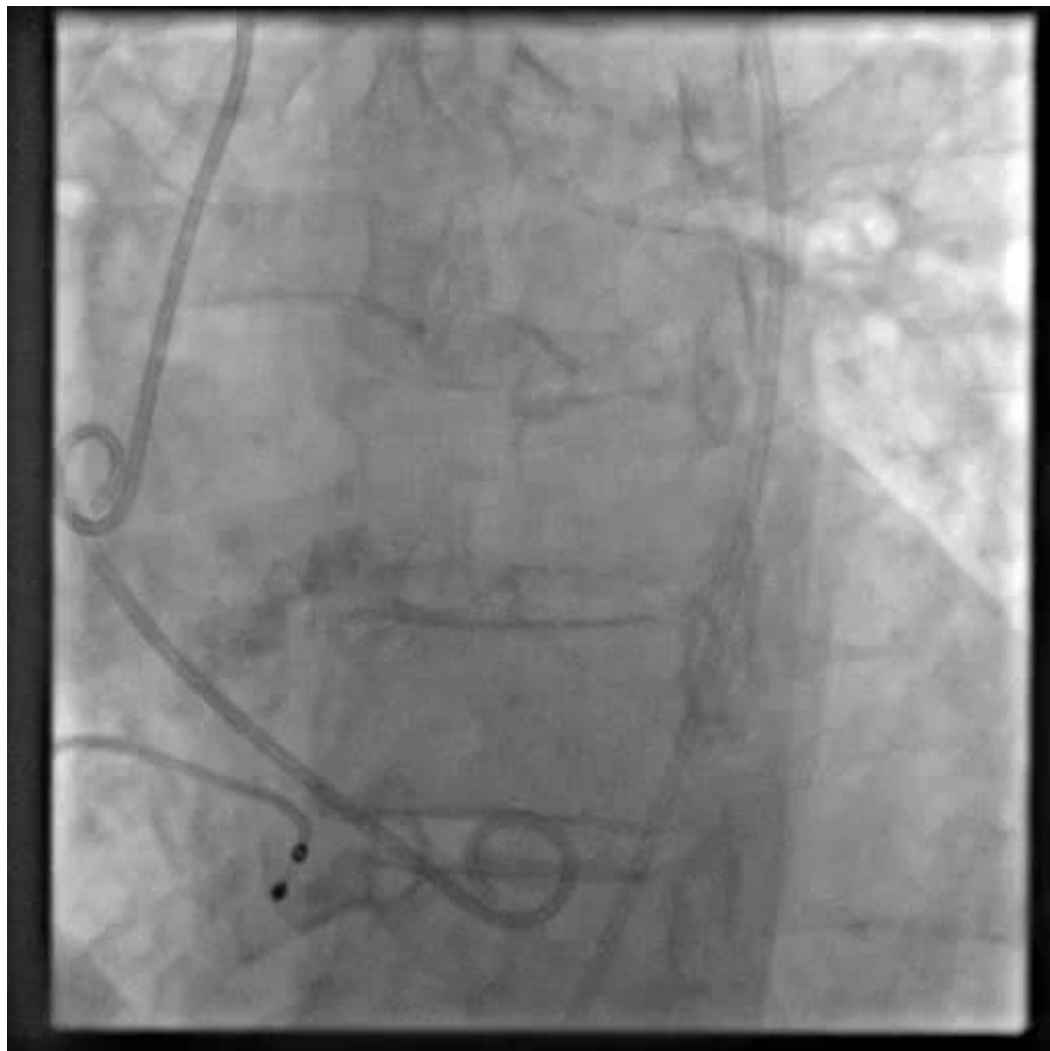

Gradient 78mmHg



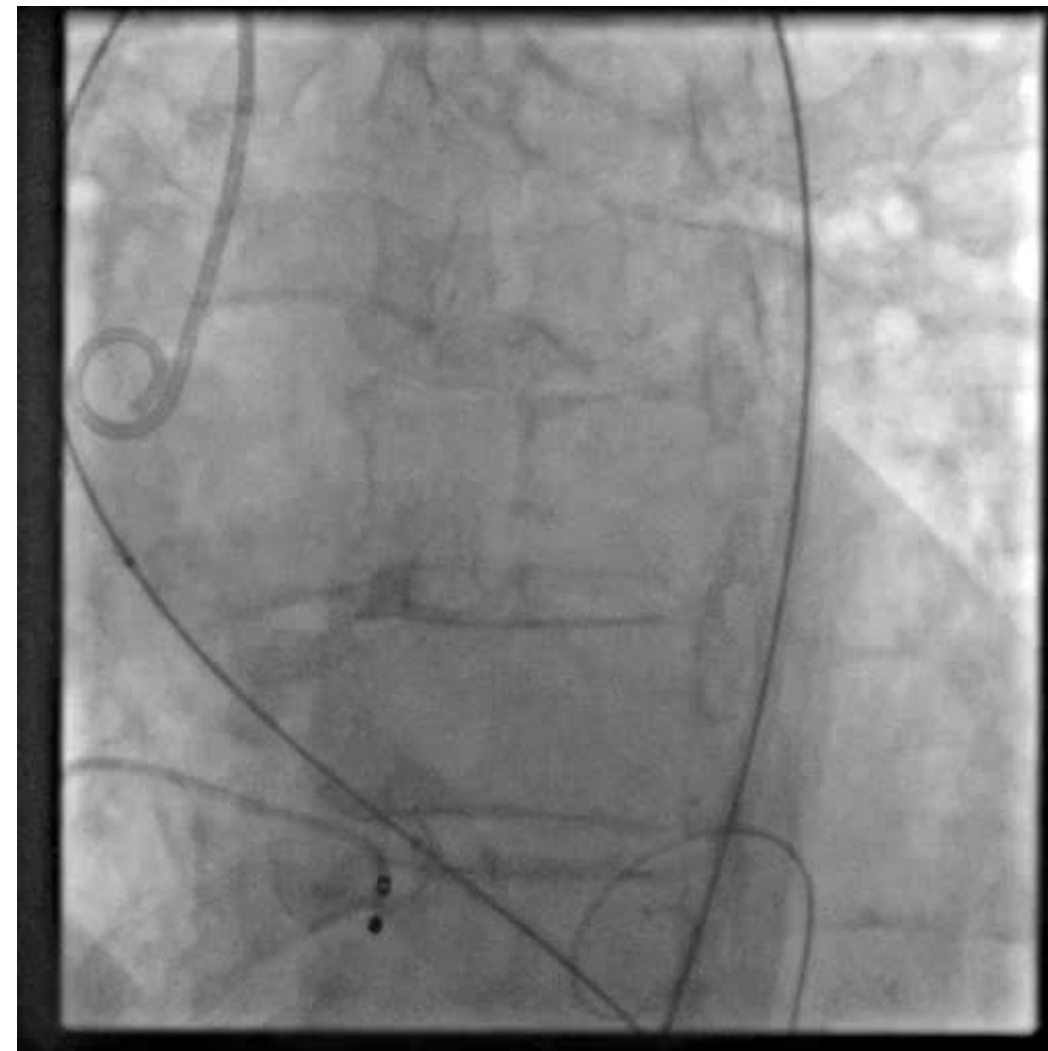

True 20mm



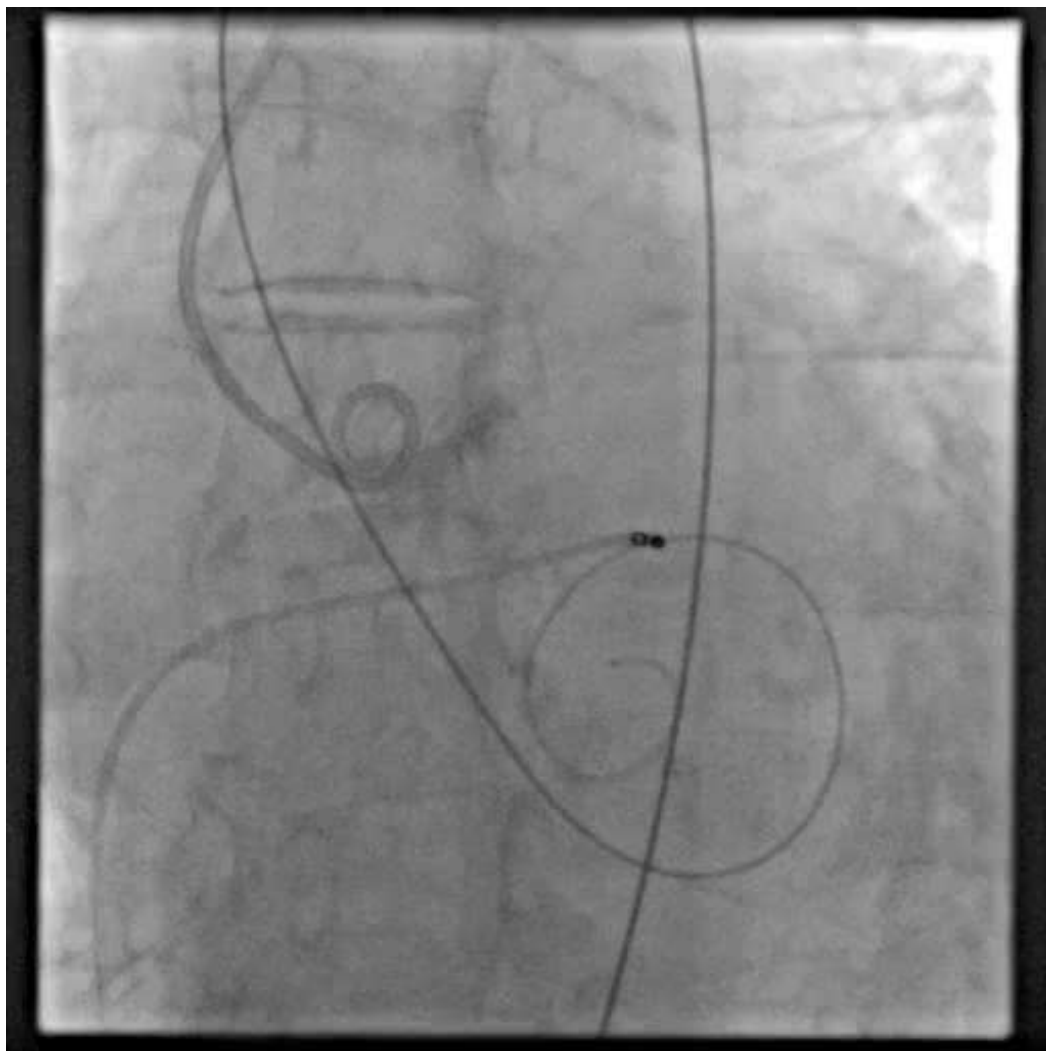

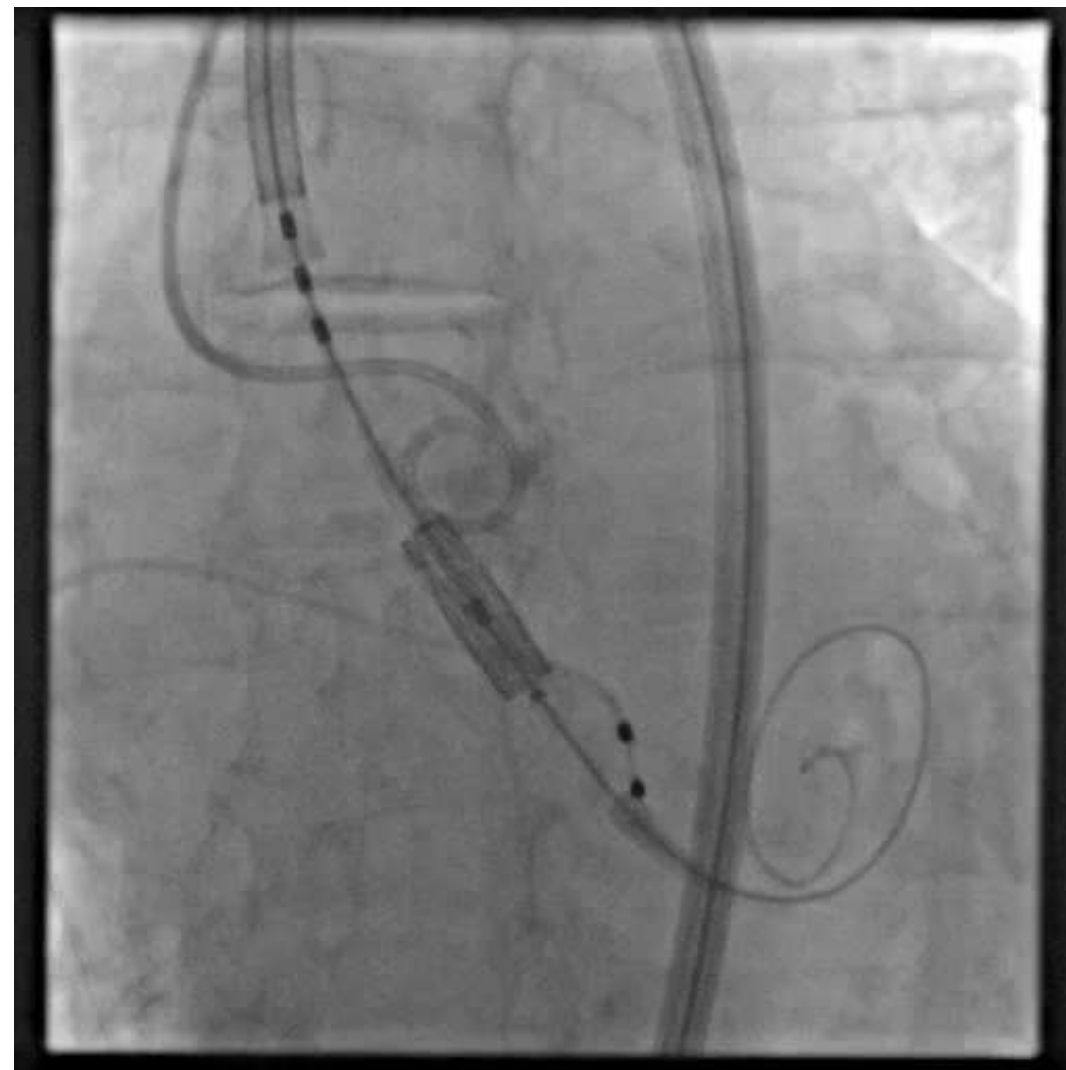

Sapien Resilia 20mm

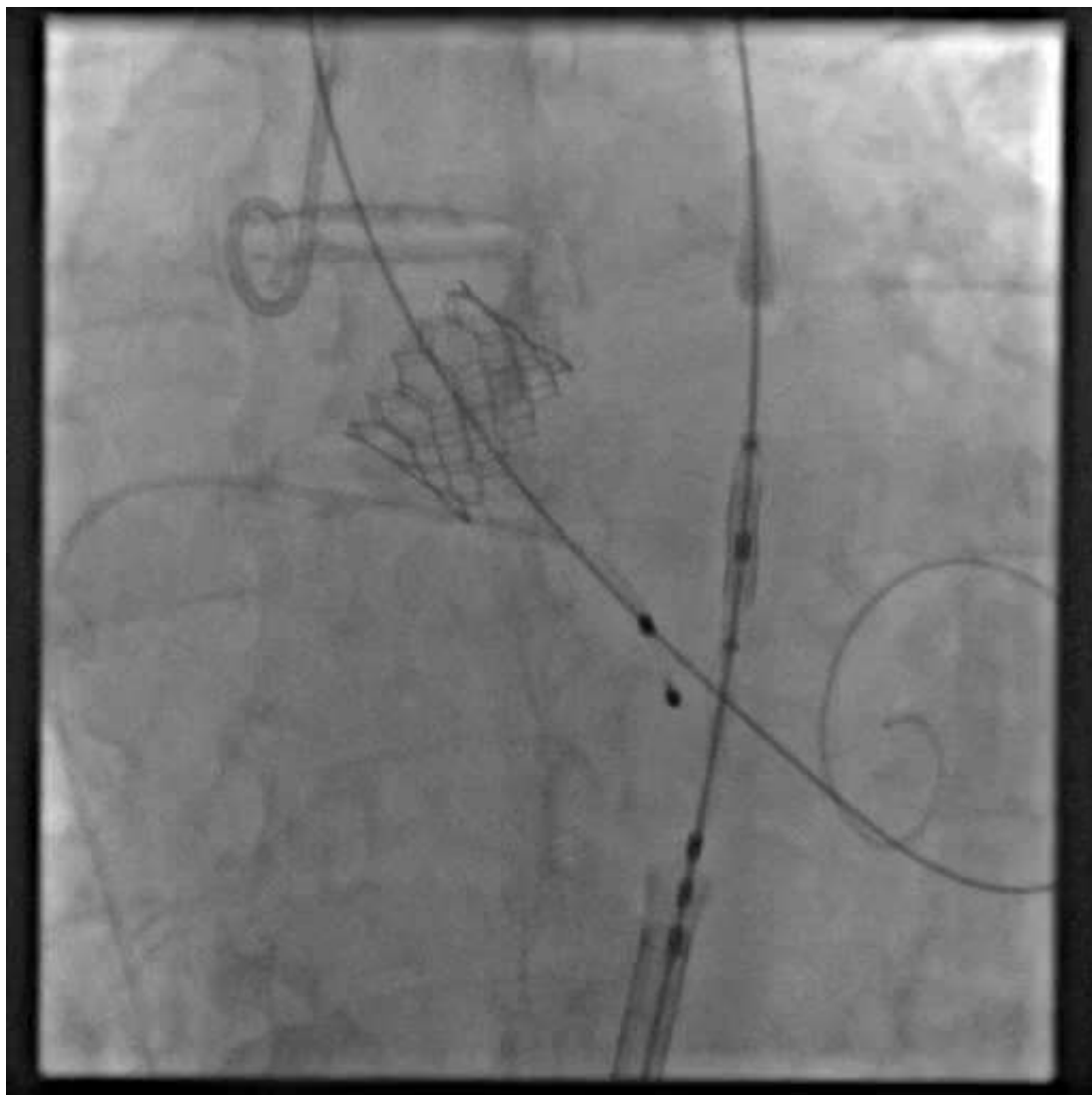

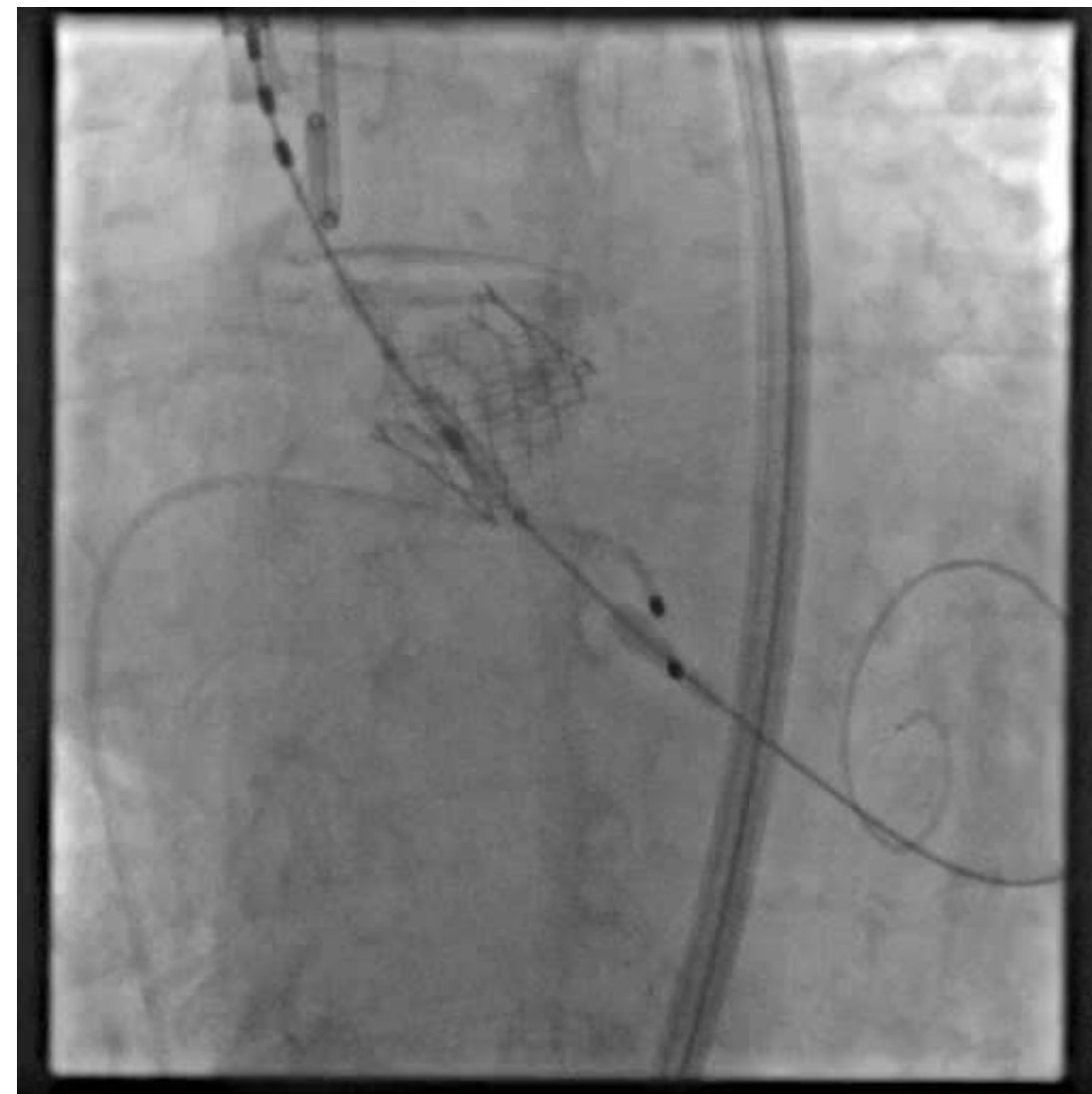

Postdilatation + 4ml)



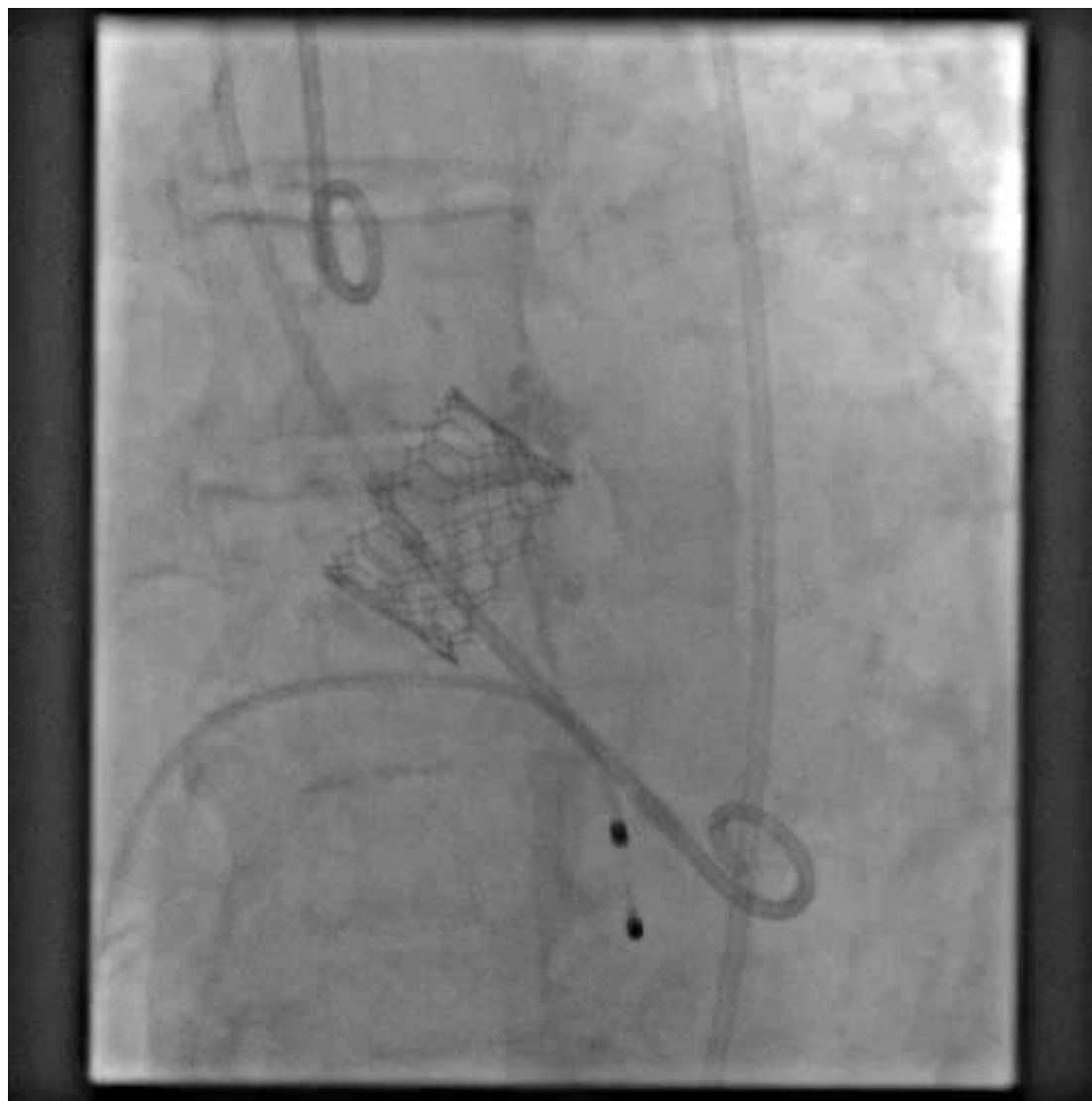

- RR 40/20
- Ventricular fibrillation
- Resuscitation / VA ECMO

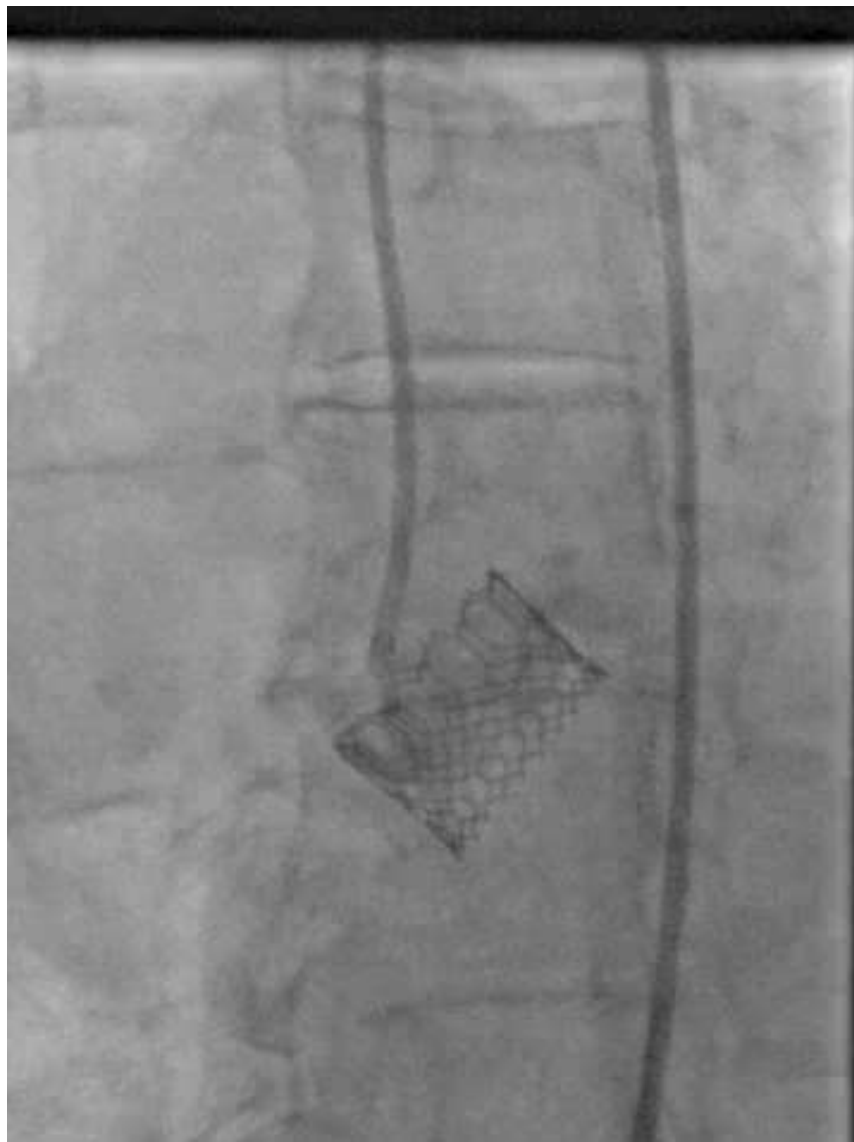

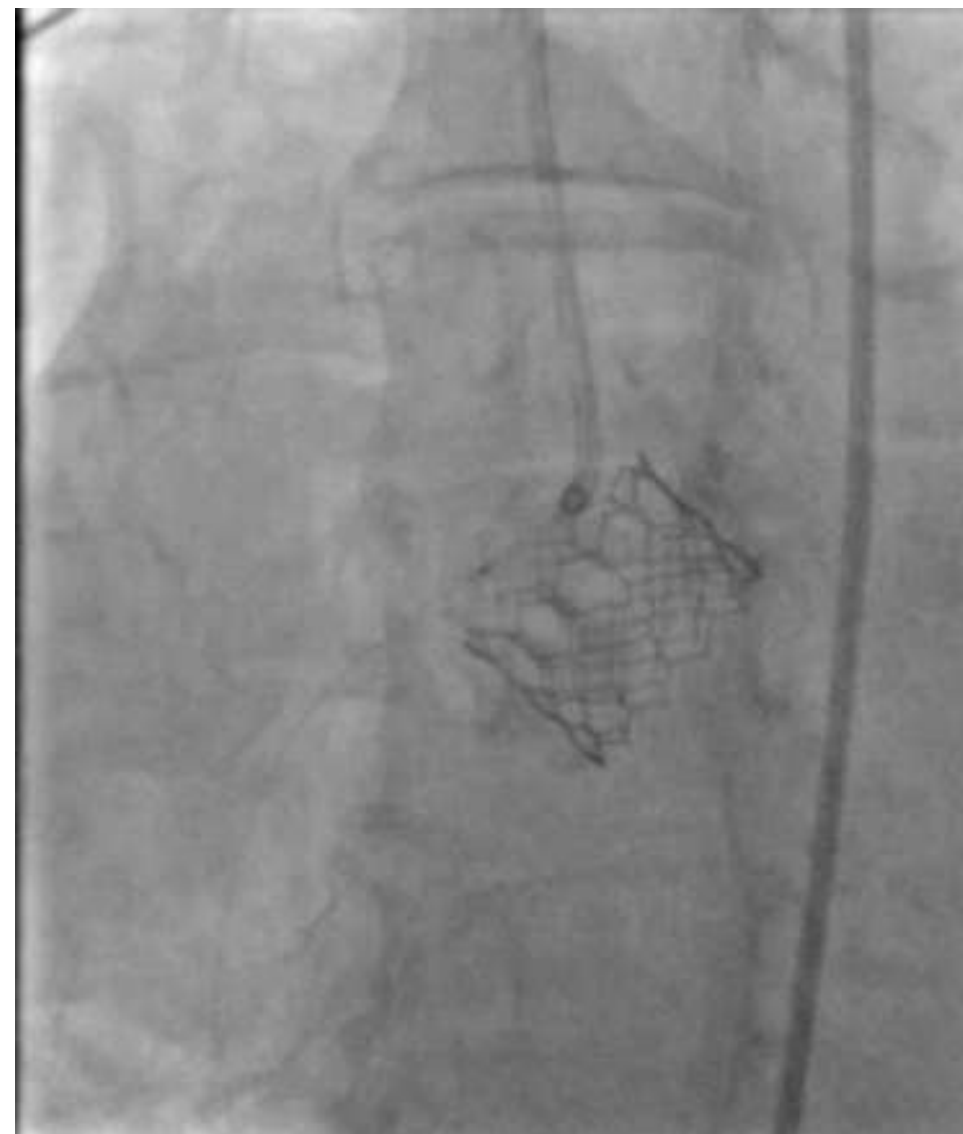

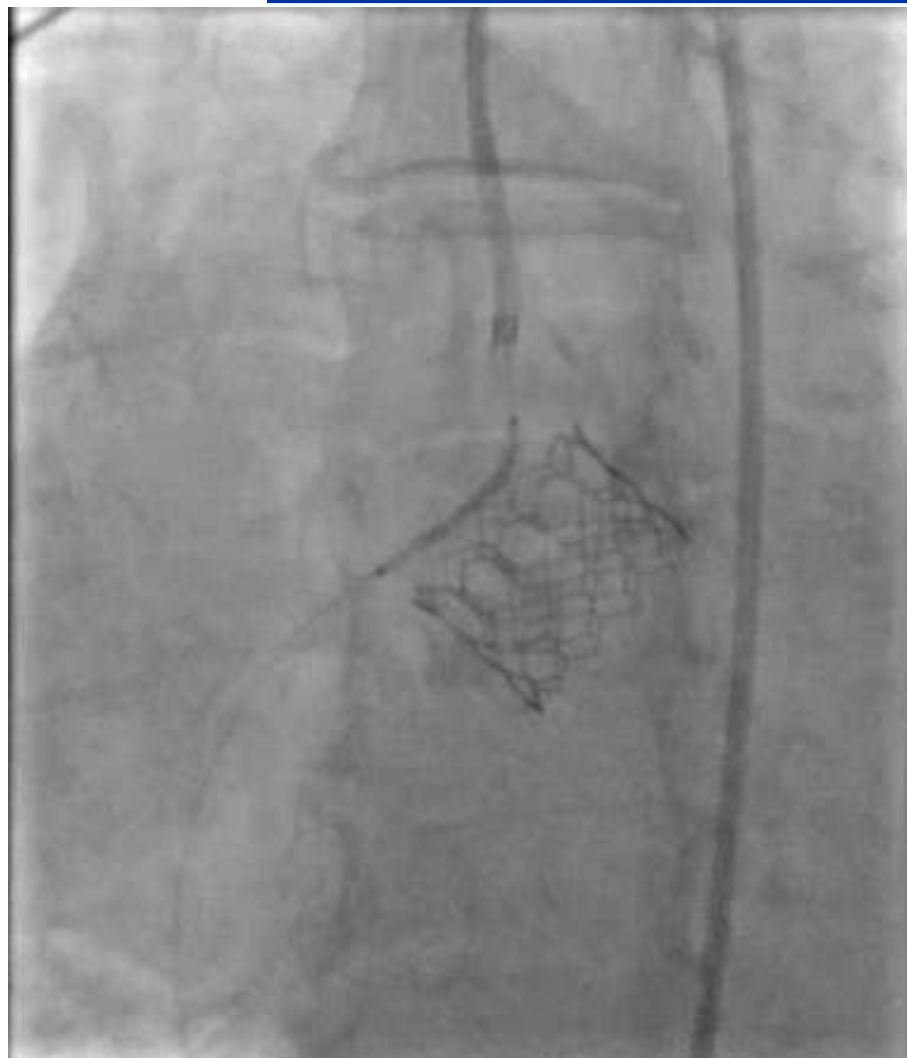

3.5/28 DES

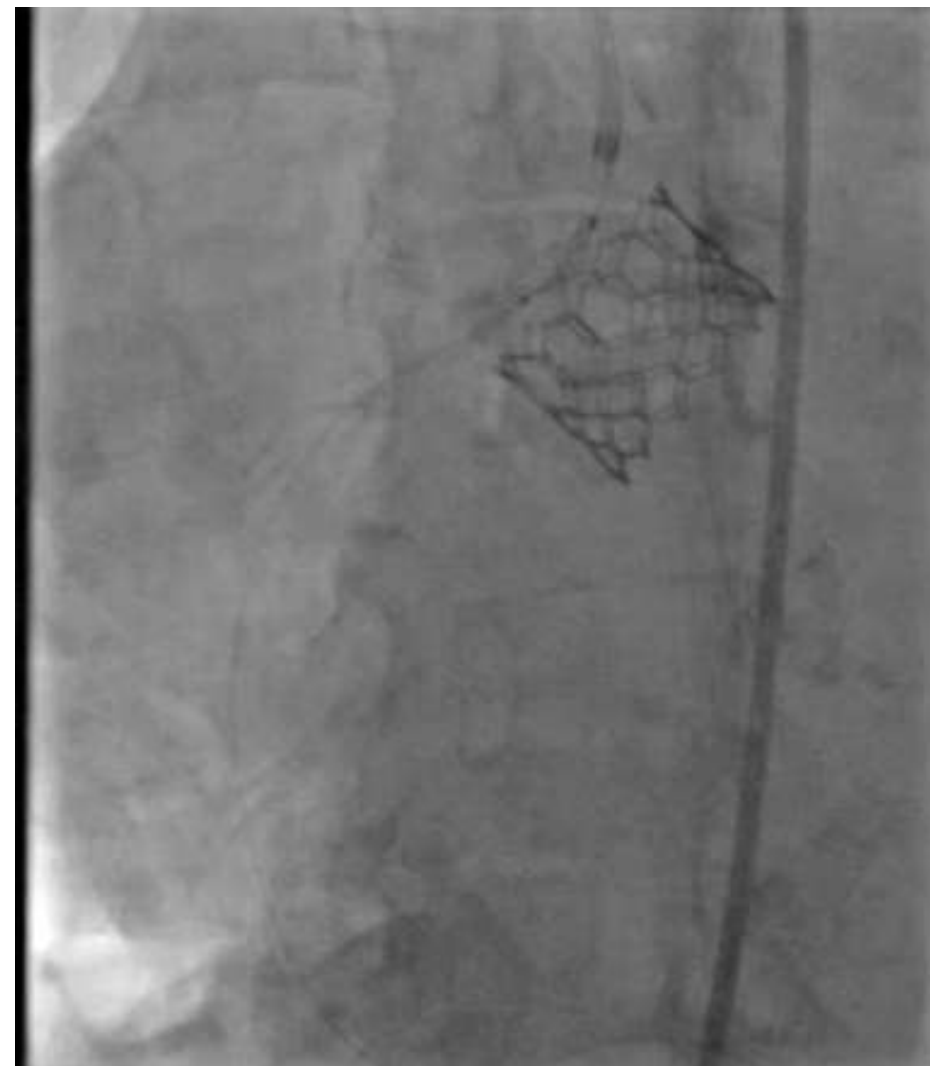

4.0/16mm DES





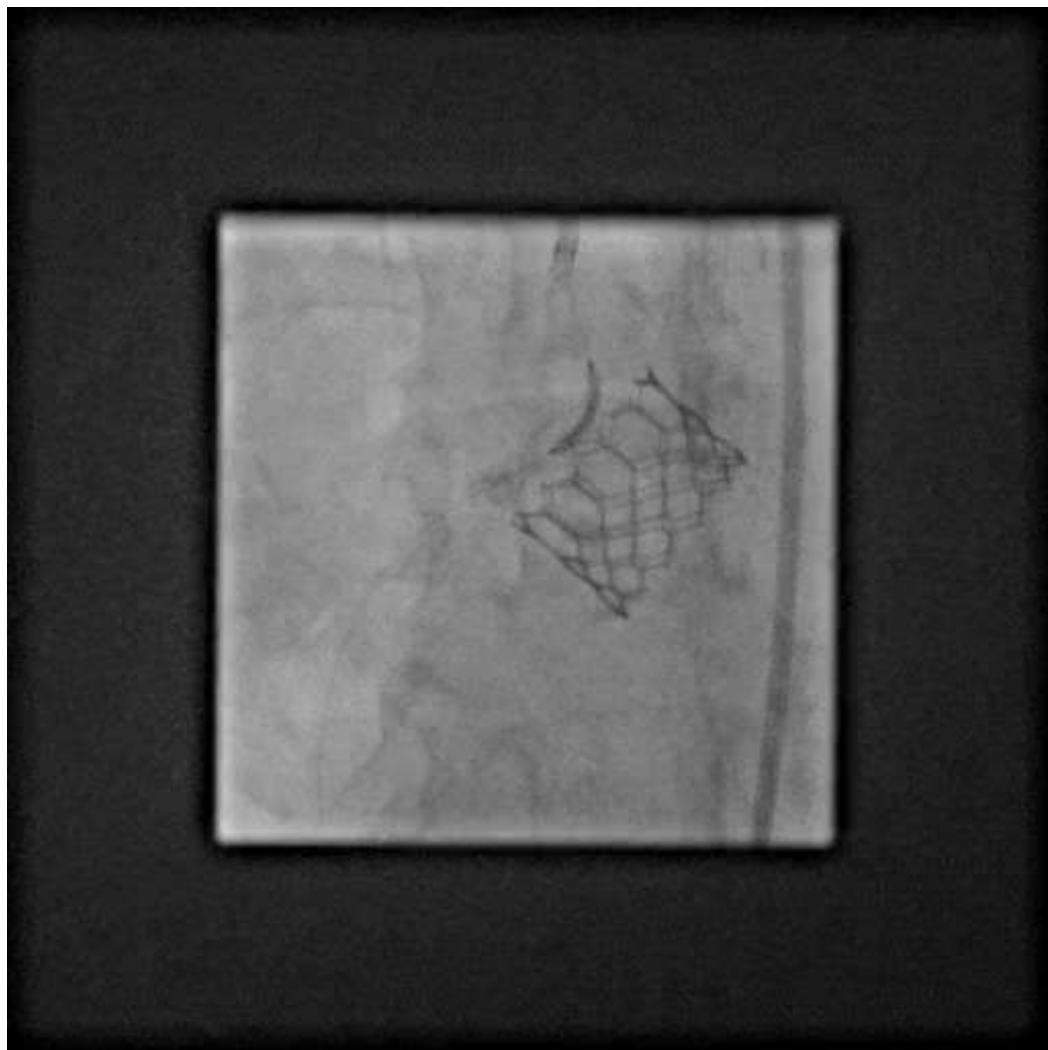

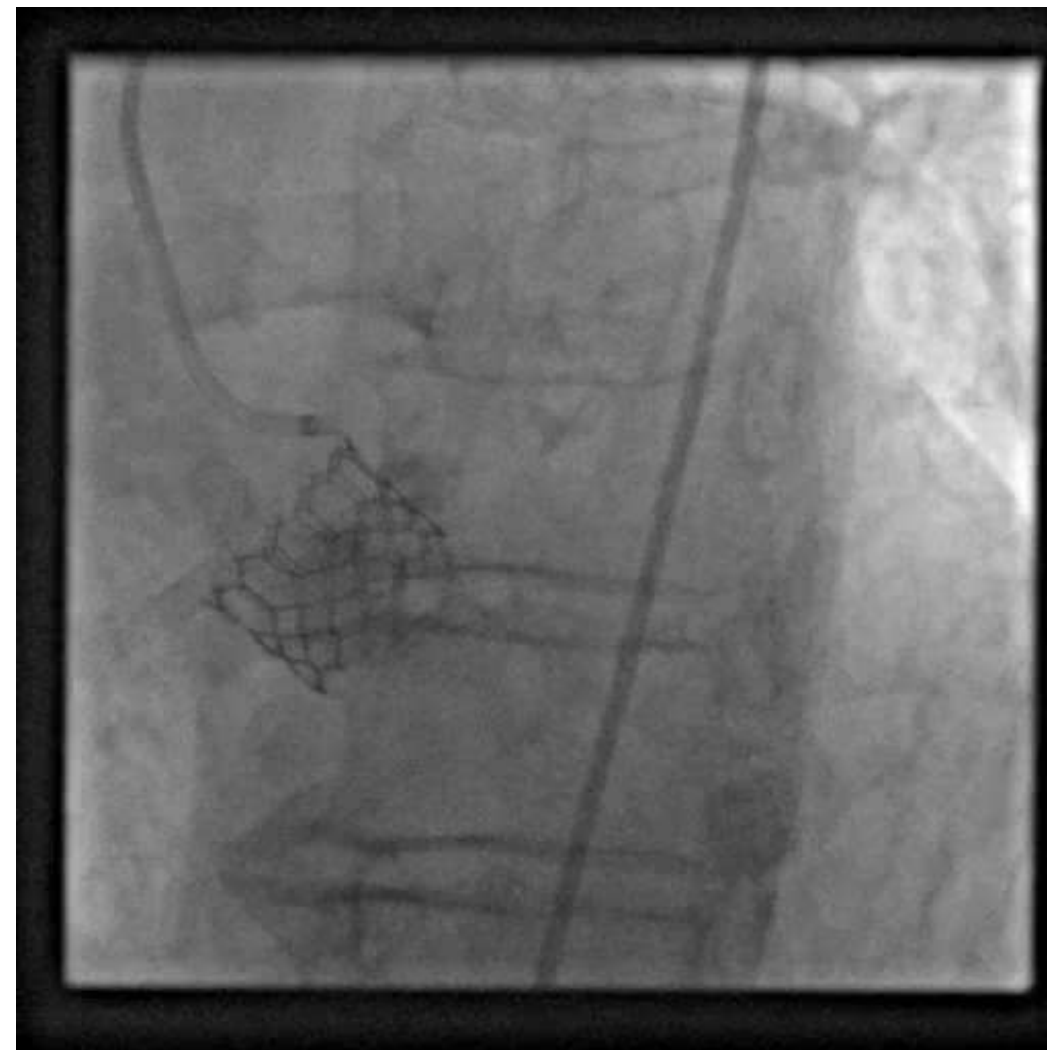

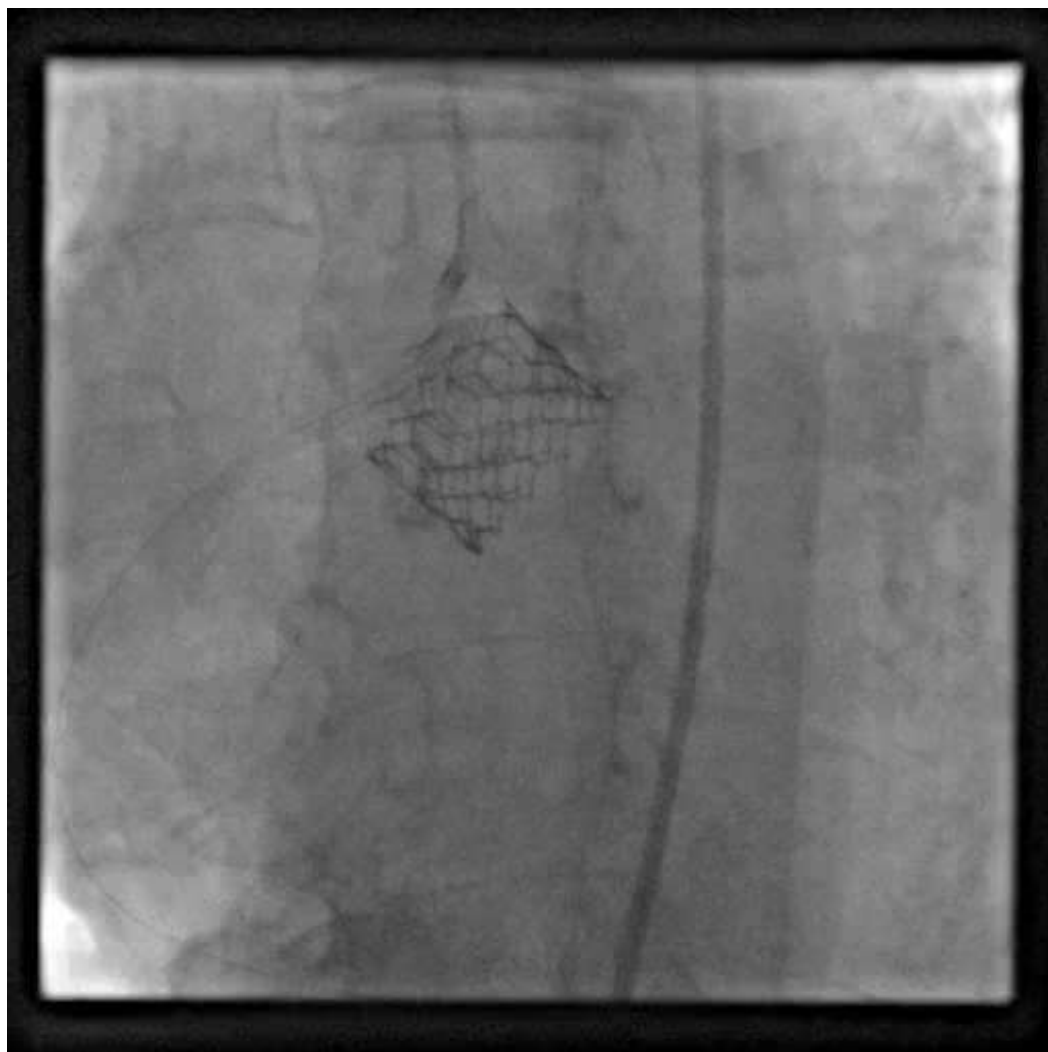

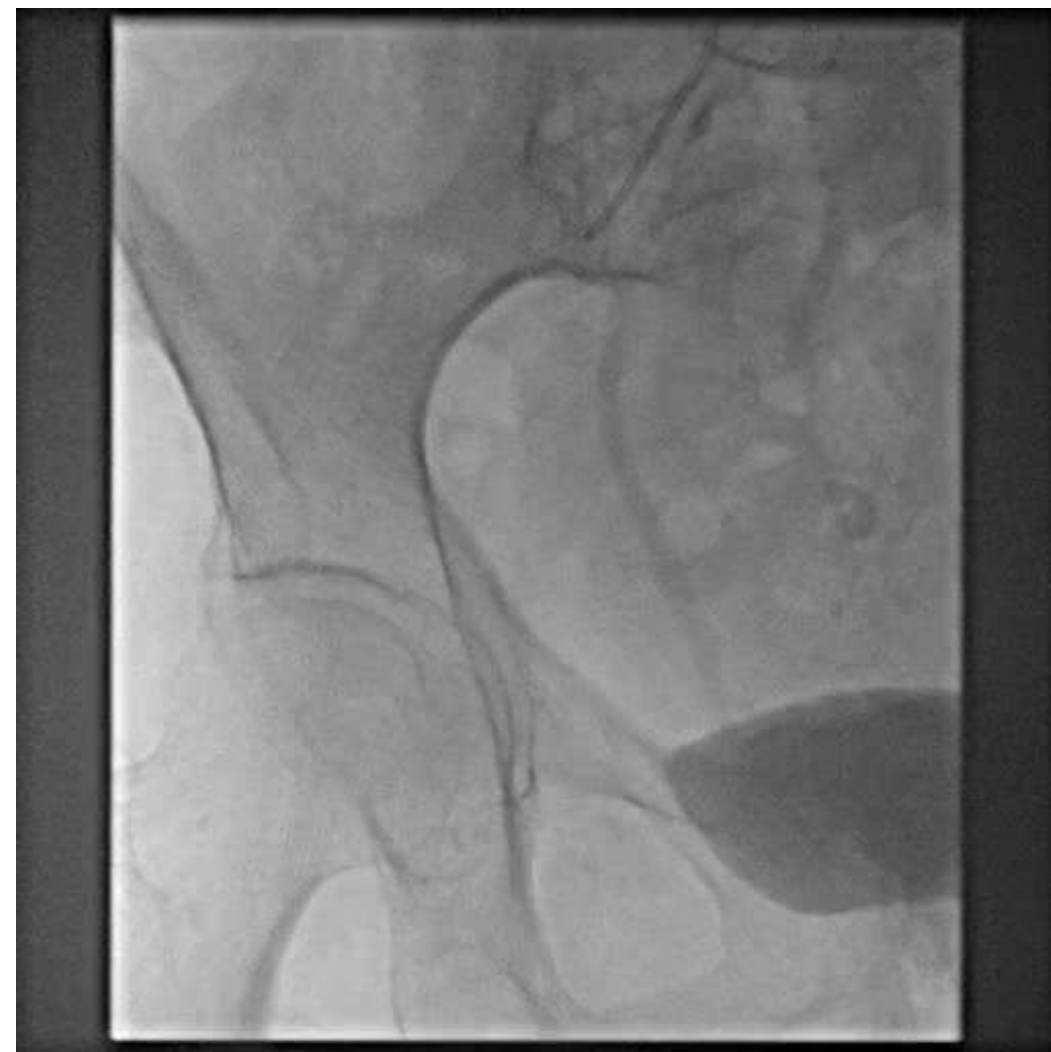

CASE 5

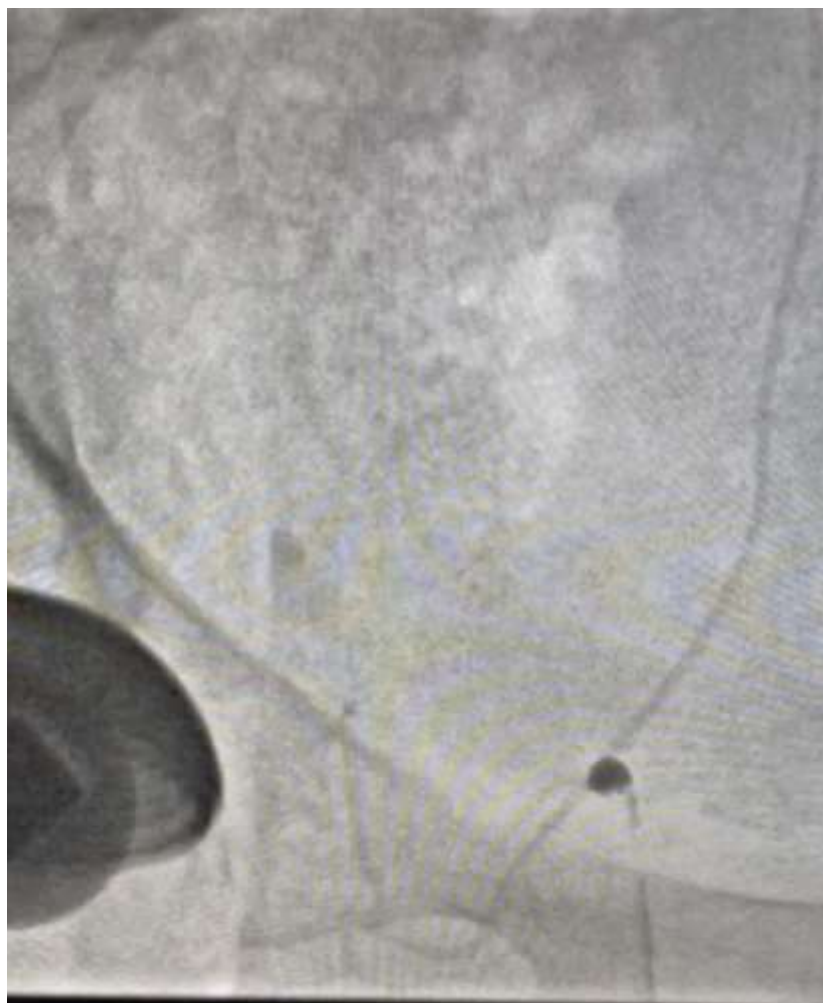

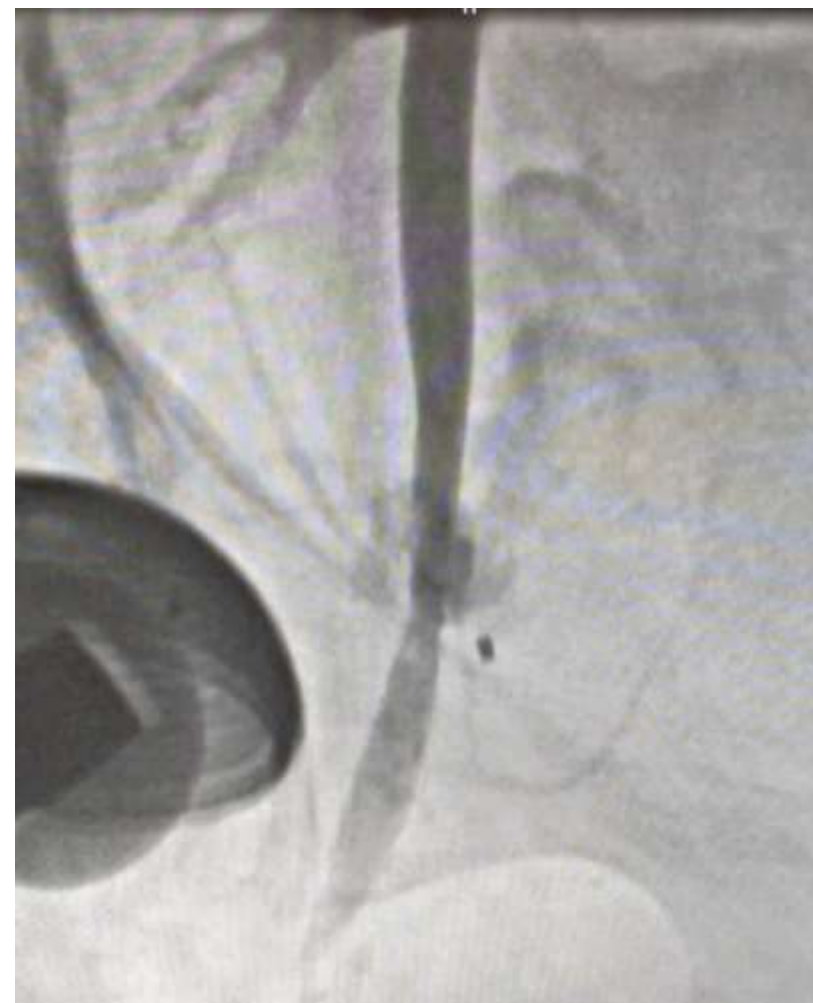

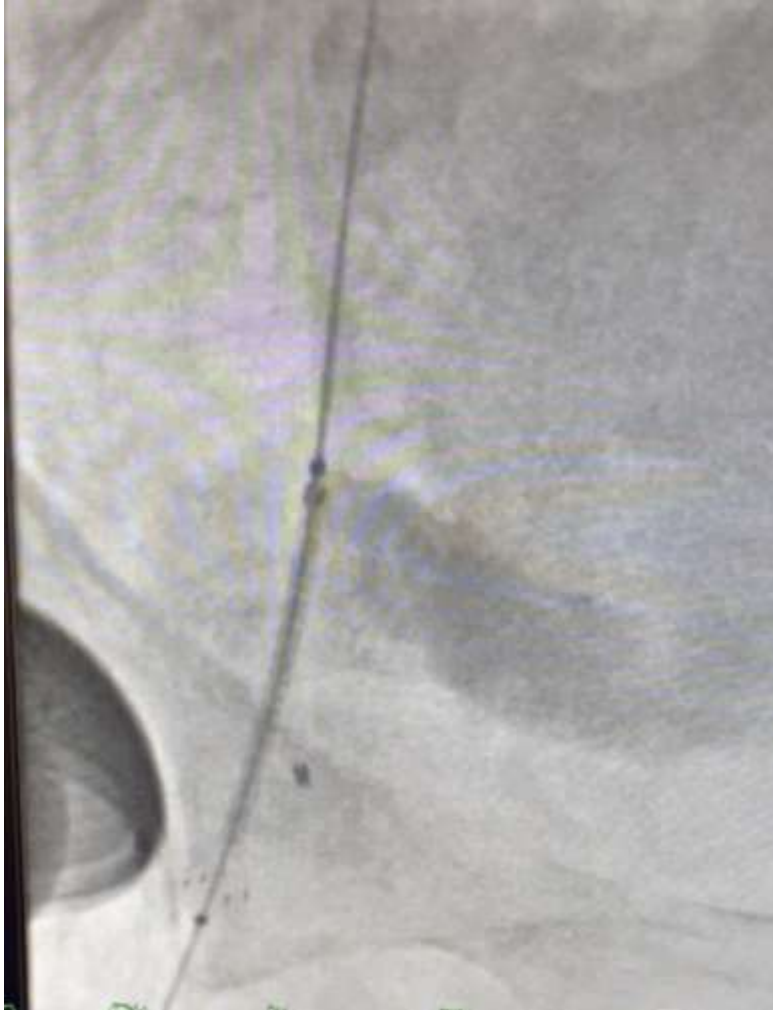

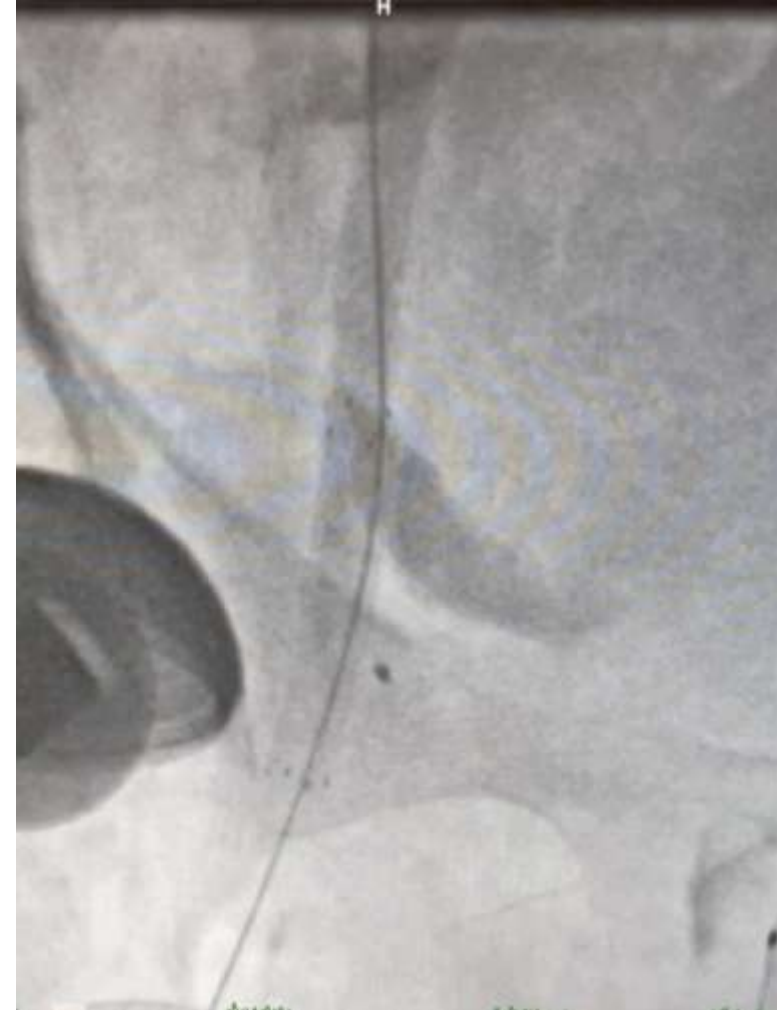

CASE 6

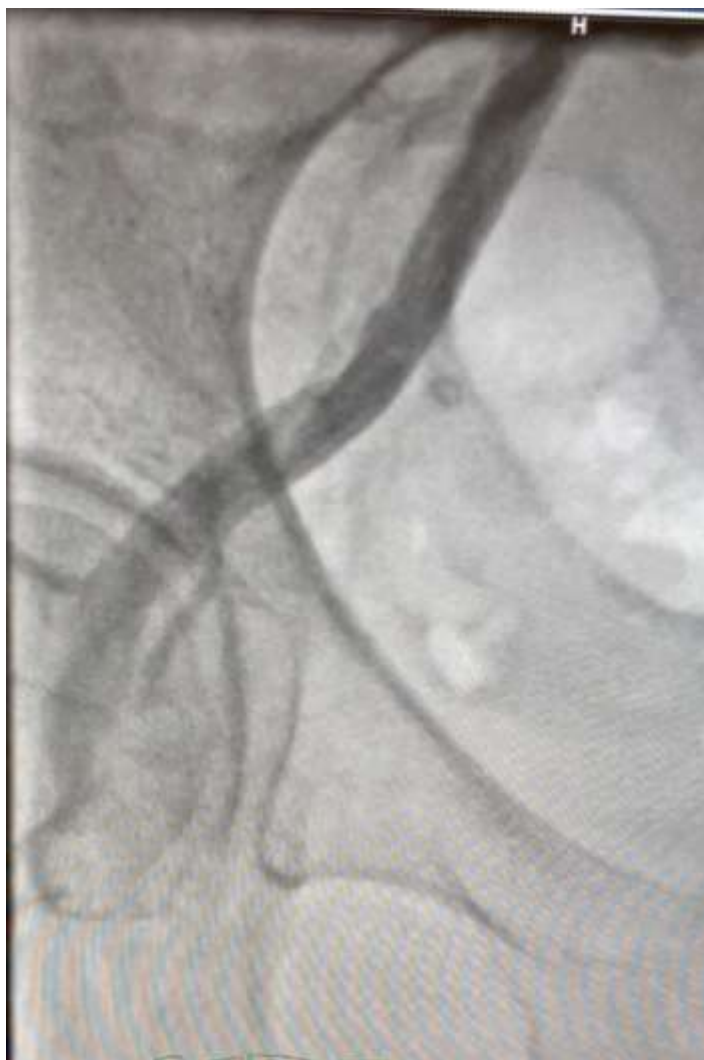

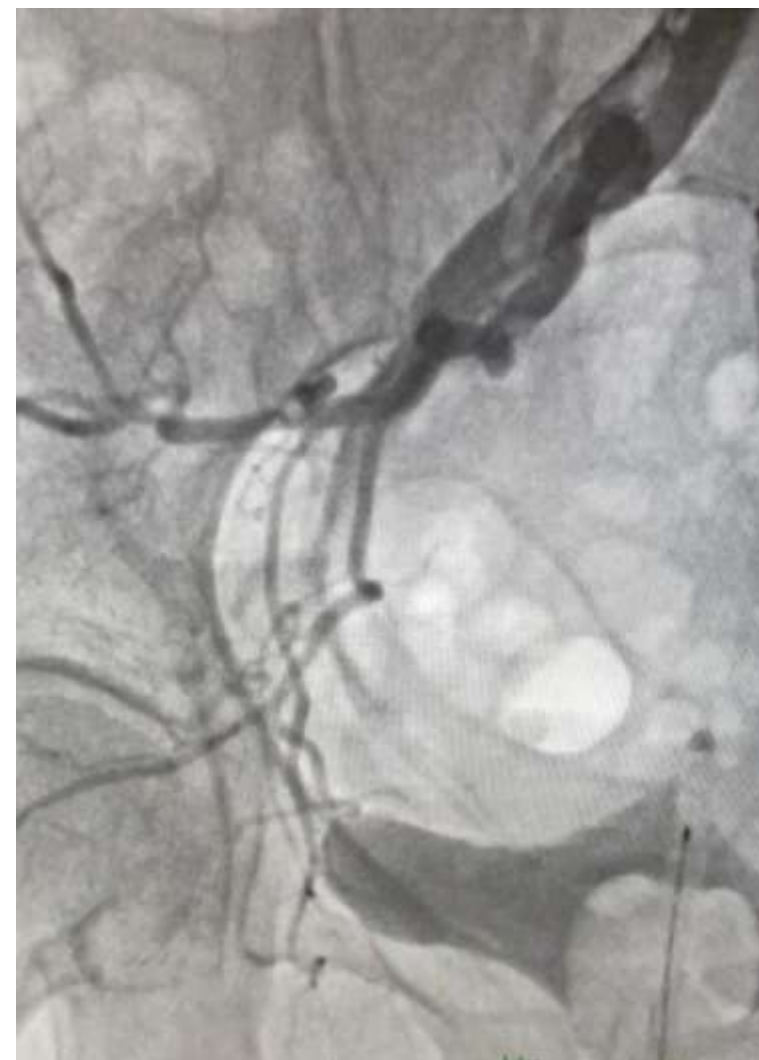

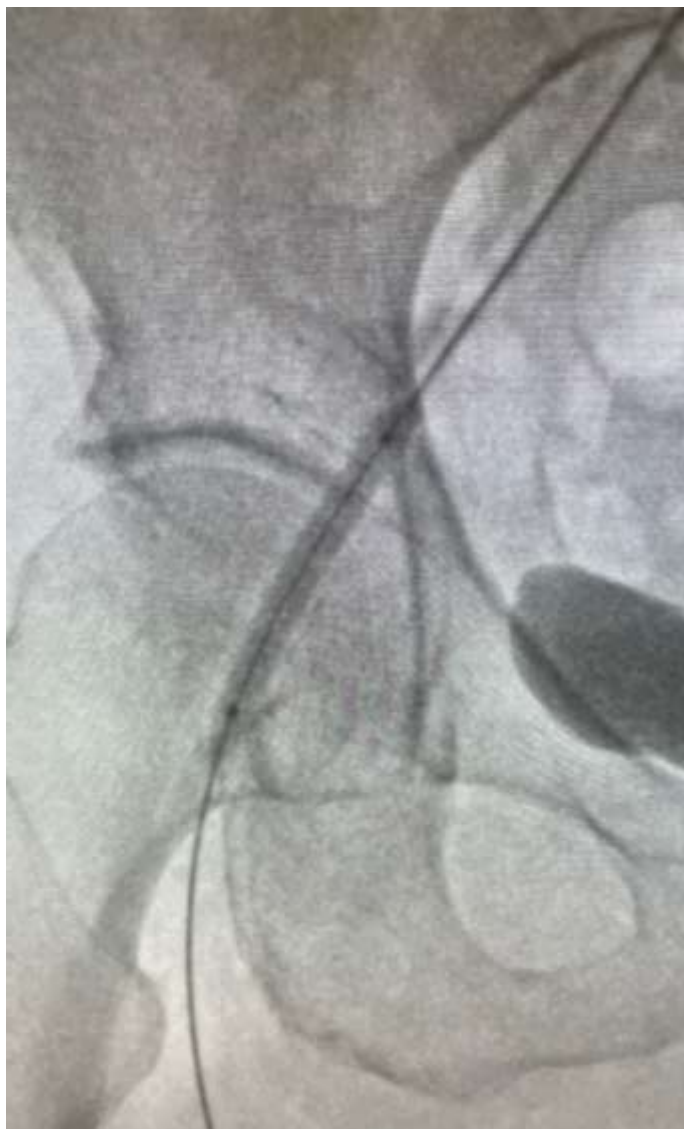

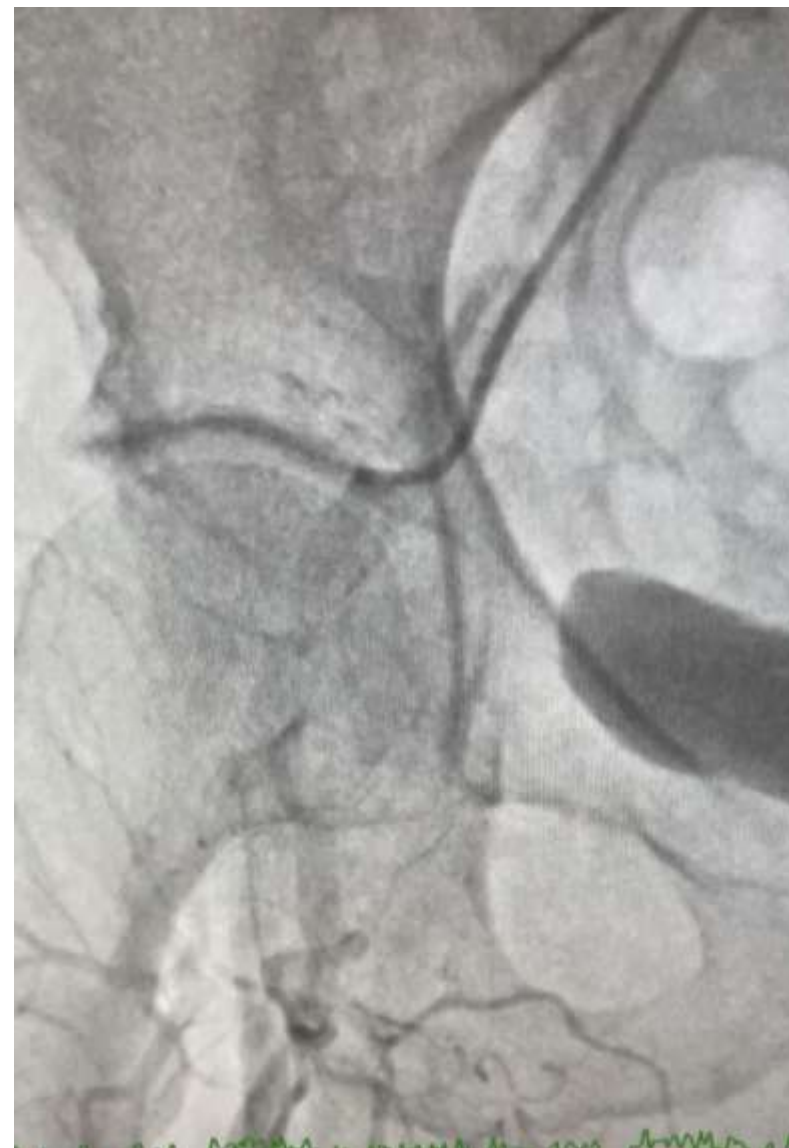

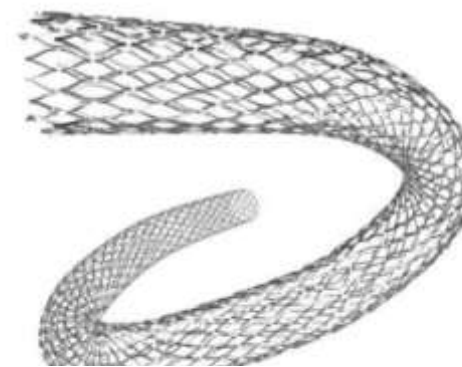

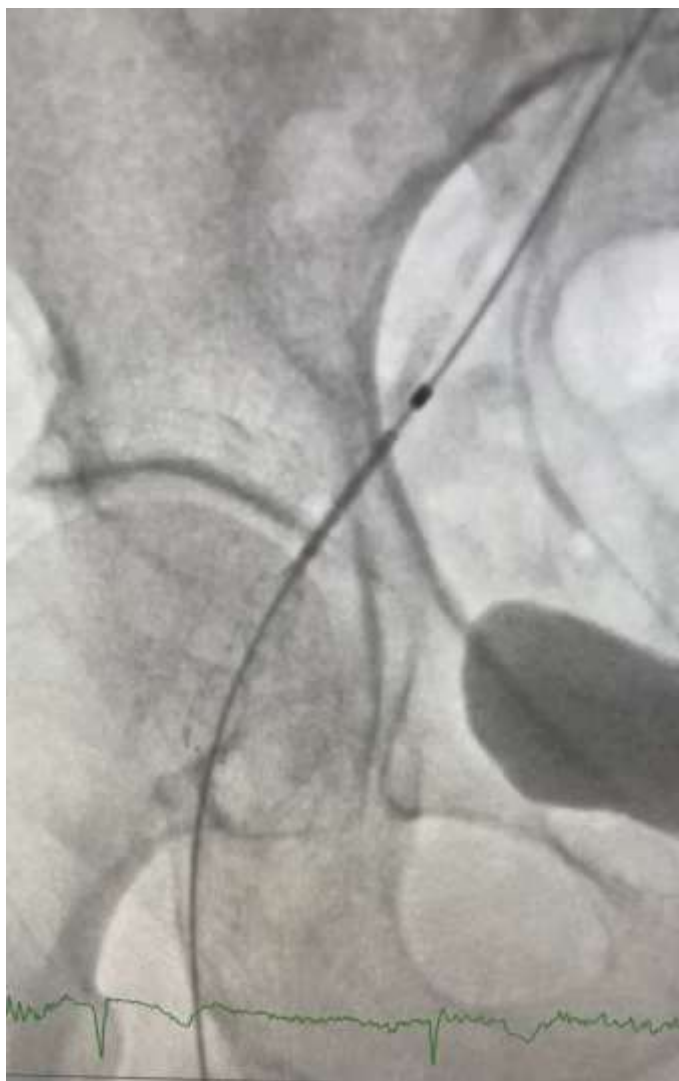

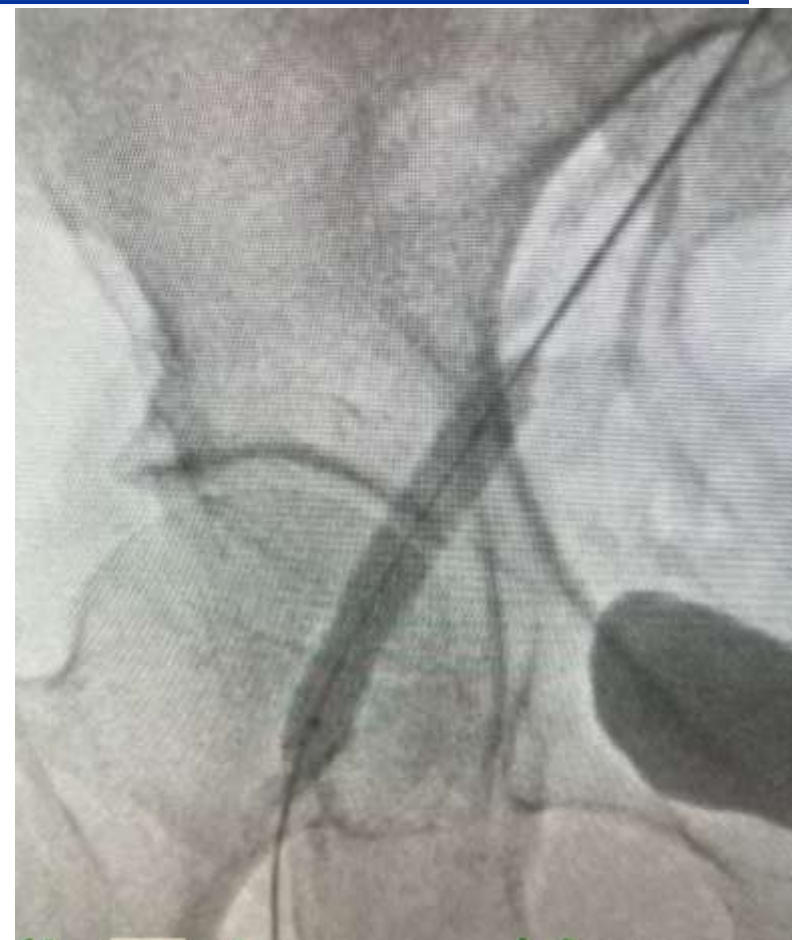

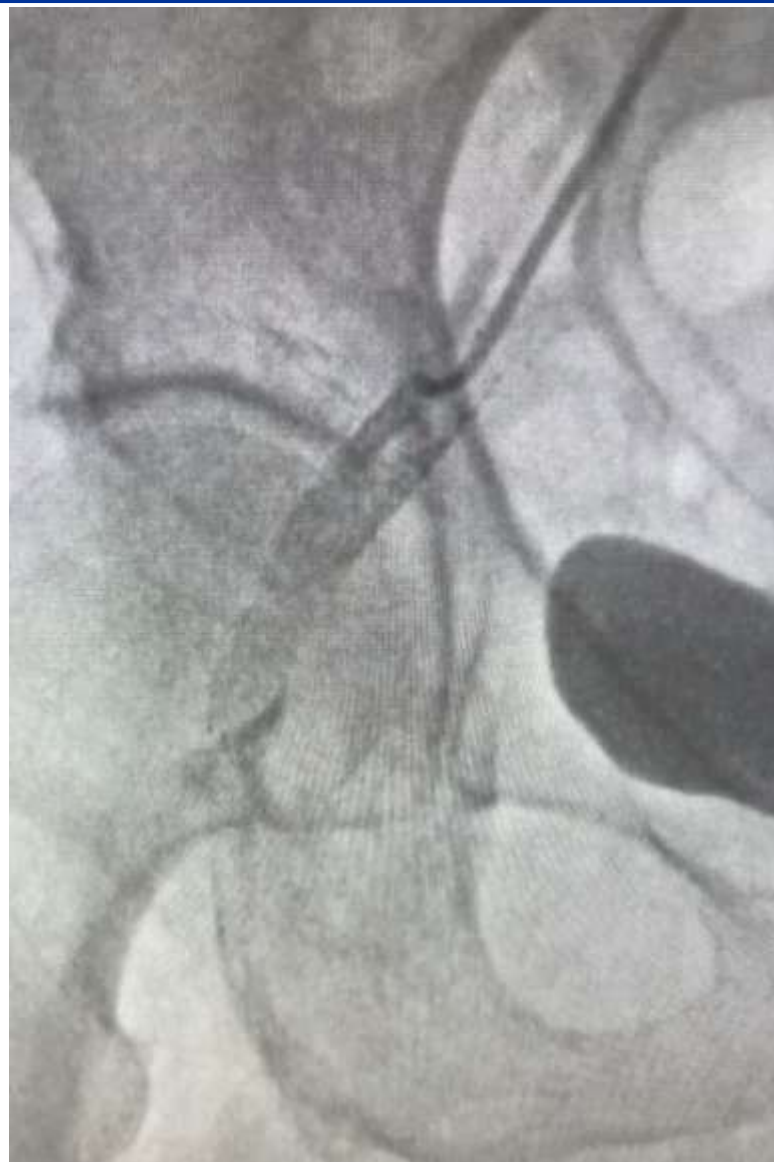

Thank

you!